

CASE REPORT

Open Access



Co-occurrence of multiple pathologies in a case of frontotemporal dementia with TBK1 mutation: first in vivo detection of alpha-synuclein and tau co-pathology

Alexander M. Bernhardt^{1,2}, Sigrun Roeber³, Viktoria Ruf^{3,4}, Elisabeth Wlasich¹, Endy Weidinger^{1,2}, Sebastian Longen⁵, Svenja V. Trossbach⁶, Johannes Gnörich⁷, Matthias Brendel⁷, Jochen Herms^{3,4}, Armin Giese⁶, Günter U. Höglinger^{1,2,4} and Johannes Levin^{1,2,4*}

Abstract

We present the case of a 74-year-old woman with behavioral variant frontotemporal dementia (bvFTD) linked to a pathogenic TANK-binding kinase 1 (TBK1) mutation (c.1349_1352del; p.Ile450Lysfs*15). During clinical workup, the patient underwent comprehensive biomarker analysis, including tau positron emission tomography (PET) and cerebrospinal fluid (CSF) seed amplification assay (SAA) for α -synuclein (α Syn). While CSF biomarkers for Alzheimer's disease were normal, the α Syn SAA was clearly positive, indicating misfolded α Syn aggregates. Tau PET revealed increased [¹⁸F]PI-2620 uptake in the basal ganglia. Genetic testing confirmed autosomal dominant TBK1-associated FTD. The patient's condition deteriorated over the following year, with rapid cognitive decline and the emergence of cortical signs. Post-mortem neuropathological analysis confirmed multiple proteinopathies: FTLTDP43 (subtype A), Lewy body disease (limbic type, Braak stage 5), argyrophilic grain disease (AGD), aging-related tau astrogliopathy (ARTAG), and primary age-related tauopathy (PART). This is the first reported TBK1-FTD case with in vivo detection of α Syn pathology via SAA and in vivo monitoring of tau pathology. The case expands the clinical and neuropathological spectrum of TBK1-associated FTD. Our findings support a broader interpretation of TBK1-associated neurodegeneration and highlight the importance of multimodal diagnostic approaches that integrate molecular, genetic, imaging, and neuropathological tools. This case also underscores the utility of α Syn SAA and tau PET in detecting co-pathologies that may otherwise remain clinically silent and illustrates the need for further studies exploring the molecular cross-talk between TBK1, tau, and α Syn pathologies.

*Correspondence:

Johannes Levin
jlevin@med.uni-muenchen.de

¹Department of Neurology, Ludwig-Maximilians-Universität München, München, Germany

²German Center for Neurodegenerative Diseases (DZNE), site Munich, Germany

³Center for Neuropathology and Prion Research, Faculty of Medicine, Ludwig-Maximilians-University Munich, Munich, Germany

⁴Munich Cluster for Systems Neurology (SyNergy), Munich, Germany

⁵Aesku.Diagnostics GmbH, Wendelsheim, Germany

⁶MODAG GmbH, Wendelsheim, Germany

⁷Department of Nuclear Medicine, LMU University Hospital, LMU Munich, Munich, Germany



© The Author(s) 2025. **Open Access** This article is licensed under a Creative Commons Attribution 4.0 International License, which permits use, sharing, adaptation, distribution and reproduction in any medium or format, as long as you give appropriate credit to the original author(s) and the source, provide a link to the Creative Commons licence, and indicate if changes were made. The images or other third party material in this article are included in the article's Creative Commons licence, unless indicated otherwise in a credit line to the material. If material is not included in the article's Creative Commons licence and your intended use is not permitted by statutory regulation or exceeds the permitted use, you will need to obtain permission directly from the copyright holder. To view a copy of this licence, visit <http://creativecommons.org/licenses/by/4.0/>.

Introduction

We report a 74-year-old female with frontotemporal dementia (FTD) linked to a pathogenic TANK-binding kinase 1 (TBK1) mutation (c.1349_1352del (p.Ile450Lysfs*15)). At autopsy, this case featured multiple neurodegenerative pathologies: frontotemporal lobar degeneration with TDP-43 proteinopathy (FTLD-TDP-43), Lewy-body disease (LBD), argyrophilic grain disease (AGD) and Primary Age-Related Tauopathy (PART). This is the first documented FTD case due to a TBK-1 mutation with in vivo detection of Lewy-body co-pathology using an α -synuclein (α Syn) seed amplification assay (SAA), alongside in vivo longitudinal tau pathology monitoring using tau PET.

Case presentation

At diagnosis, the patient, a right-handed 74-year-old woman, was assessed following a two-year history of behavioral changes including increased apathy, neglect of self-care, and substance use, consistent with behavioral variant FTD [1]. Motor function was intact with no signs of upper motor neuron disease or extrapyramidal/parkinsonian features (no rigidity, tremor, or bradykinesia).

Neuropsychological testing including the Consortium to Establish a Registry for Alzheimer's Disease (CERAD) battery showed normal processing speed and attention,

slight backward digit span impairment, and significant deficits in verbal learning, though recognition remained intact. Executive functions were mildly to moderately impaired, especially in inhibition and flexibility, with increased impulsivity. Language and visuo-constructive skills were within normal limits (see Table 1 for full scores).

Cerebrospinal fluid (CSF) analysis was performed using the INNOTEST® ELISA platform (Fujirebio Europe N.V., Belgium) out of clinical routine CSF examination, revealing normal β -amyloid, phosphorylated tau₁₈₁, and total tau levels. A positive α Syn SAA indicated the presence of misfolded α Syn aggregates suggestive of Lewy-body pathology. Using our previously validated α Syn SAA [2], CSF from 20 age- and sex-matched individuals without any clinical or biomarker evidence of neurodegenerative disease showed no seeding activity. Other CSF parameters were normal, with no evidence of infection or inflammation. The initial tau PET scan at diagnosis revealed increased [¹⁸F]PI-2620 tracer uptake in the basal ganglia, particularly on the left side with a quantitative standard uptake value ratio SUVR of 1.28, while cortical areas did not exhibit significant [¹⁸F]PI-2620 tracer uptake (Fig. 1a). Genetic analysis used a targeted dementia/FTD-ALS gene panel (APOE, APP, CHMP2B, CSF1R, DNAJC5, DNMT1, EPM2A, GRN, ITM2B, MAPT,

Table 1 Neuropsychological test results at baseline and one-year follow-up. Summary of raw scores and corresponding Z-scores (or percentile ranks) for key cognitive domains, demonstrating progression of memory, executive, language, and visuospatial impairments over one year. N/A indicates that the test was not administered at follow-up because the patient was too cognitively impaired to complete it. Word list recognition Z-score at follow-up could not be calculated due to false positives. Abbreviations: WMS-R=Wechsler Memory Scale-Revised

Test	Baseline	One-Year Follow-Up
Mini-Mental State Examination (MMSE)	25/30	24/30
Word List Learning	13 (3/5/5) (Z-score=-2.64)	7 (1/3/3) (Z-score=-4.49)
Word List Recall	5 (Z-score=-1.21)	1/10 (Z-score=-3.18)
Word List Savings	100% (Z-score=0.93)	34% (Z-score=-2.71)
Word List Intrusions	1 (Z-score=-0.82)	7 (Z-score=-2.61)
Word List Recognition	10 correct, 0 false positives (Z-score=0.68)	7/10 correct, 2 false positives
Discriminability	100%	75% (Z-score=-3.00)
Constructional Praxis	11 (Z-score=-1.35)	10 (Z-score=-0.36)
Constructional Praxis Recall	8 (Z-score=-0.13)	3 (Z-score=-2.03)
Constructional Praxis Savings	73% (Z-score=-0.43)	30% (Z-score=-1.97)
Semantic Fluency (Animals)	17 (Z-score=-0.59)	11 (Z-score=-1.82)
Phonemic Fluency (S-words)	8 (Z-score=-0.29)	6 (Z-score=-1.35)
Naming (Boston Naming Test – 15 items)	14/15 (Z-score=0.13)	12/15 (Z-score=-1.24)
Trail-Making Test A	43 s (Z-score=0.31)	61 s (Z-score=-0.76)
Trail-Making Test B	98 s (Z-score=0.56)	N/A
Trail-Making Test B/A	2.3 (Z-score=-0.31)	N/A
Memory: Digit Span (WMS-R) - forward	5 (Percentile Rank=15)	N/A
Memory: Digit Span (WMS-R) - backward	3 (Percentile Rank=5)	N/A
Executive Function: Color-Word Interference Test (Stroop Test) - processing speed (III)	31 s (Percentile Rank=27–35)	N/A
Color-Word Interference Test (Stroop Test) - interference condition (III)	76 s (Percentile Rank=9–13)	N/A
Color-Word Interference Test (Stroop Test) - interference control (III-II)	46 s (Percentile Rank=9–13)	N/A

a) *Ante-mortem* tau PET: Tau pattern imaging



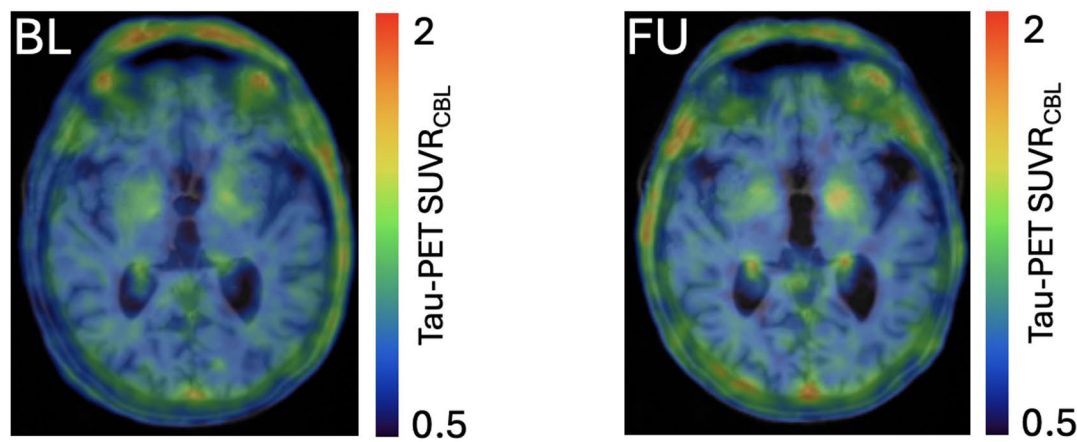

b) *Ante-mortem* biomarkers in CSF at BL

Parameter	Value	Reference Range
β -Amyloid ₁₋₄₂	1433 pg/ml	> 375
β -Amyloid ₁₋₄₀	17924 pg/ml	NA
β -Amyloid-Ratio _{42/40}	8.0%	> 5.5
Total tau	382.21 pg/ml	< 445
Phospho-tau ₁₈₁	50.60 pg/ml	< 61

c) *Ante-mortem* CSF α Syn SAA at BL



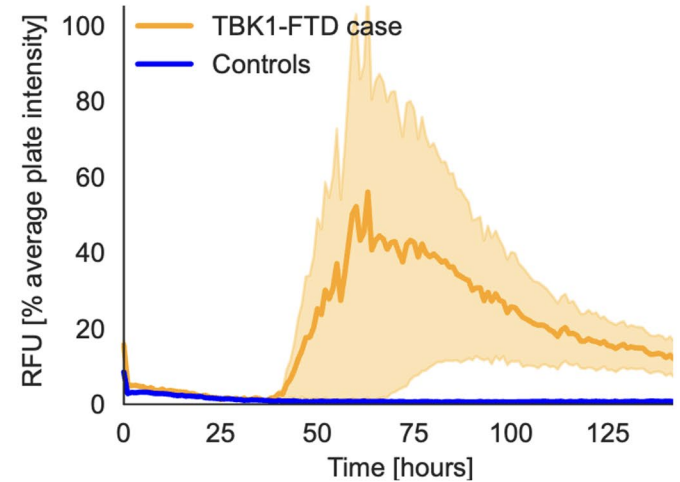

Post-mortem confirmed neuropathological features

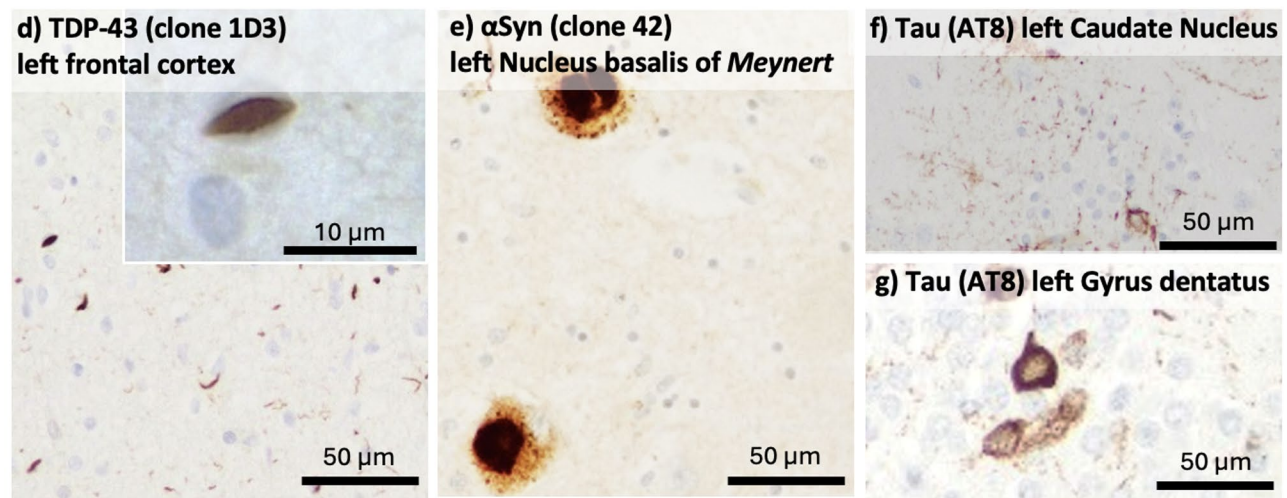

Fig. 1 (See legend on next page.)

(See figure on previous page.)

Fig. 1 *Ante-mortem* detection of *post-mortem* confirmed pathologies as well as immunohistochemistry of presented case. **(a)** Ante-mortem tau PET at baseline (BL) and one year later at follow-up (FU): tau pattern imaging with standard uptake value ratios (SUVR). **(b)** *Ante-mortem* biomarkers in cerebrospinal fluid (CSF) at diagnosis indicating the absence of Alzheimer pathology **(c)** *Ante-mortem* CSF α Syn Seed Amplification Assay (SAA) at BL indicating the presence of Lewy-body (LB) pathology in the TBK1-FTD case (yellow curve) versus absence of signal in controls without clinical and biomarker evidence of neurodegenerative disease (blue curve, $n=20$). Relative fluorescence unit (RFU) values are normalized to the maximum intensity of fluorescence of the respective experimental plate. Each curve represents the average of the four replicates $\pm$ standard error of the mean. **(d)** TDP-43 pathology (clone 1D3) of the left frontal cortex **(e)** Moderate number of Lewy bodies and Lewy neurites (clone 42) in the left Nucleus basalis of *Meynert* **(f)** AT8 positive, mainly glial tau aggregates of the left Caudate Nucleus **(g)** AT8 positive, neuronal tau aggregates in the left Gyrus dentatus consistent with argyrophilic grain disease (AGD) pathology

NHLRC1, NOTCH3, OPTN, PRNP, PSEN1, PSEN2, SQSTM1, TARDBP, TBK1, TREM2, TUBA4A, TYROBP, UBQLN2, VCP), plus C9orf72 repeat expansion and APOE4 genotyping. This identified a pathogenic TBK1 mutation (c.1349_1352del (p.Ile450Lysfs*15)), consistent with autosomal dominant inheritance and resulting in TBK1 haploinsufficiency [3] - and revealed no other pathogenic or likely pathogenic variants. The patient's three-year-younger sister was also diagnosed with a behavioral variant FTD carrying the same pathogenic TBK1 mutation, while no other family members had a history of neurodegenerative diseases.

One year later, the patient exhibited marked cognitive decline, dysphagia, and significant weight loss (BMI 17.0). Neurological assessment showed brisk symmetric reflexes and ideomotor apraxia, indicative of cortical dysfunction. No parkinsonian features (rigidity, tremor, bradykinesia) emerged. At one-year follow-up, neuropsychological reassessment documented decline across all cognitive domains. Verbal memory was severely reduced: learning and delayed recall scores were markedly lower, and recognition accuracy decreased substantially. Both semantic and phonemic fluencies were significantly lower. Executive tasks requiring cognitive flexibility, inhibition, and working memory exhibited pronounced slowing, increased errors, and failure to complete certain measures due to cognitive fatigue. Visuo-constructive copying remained largely intact, but delayed recall of visuospatial designs was significantly impaired. These findings indicate progressive, multifocal cognitive deterioration with relative preservation of basic visuoconstruction (see Table 1). A follow-up tau PET at the one-year mark showed a slight increase in basal ganglia [18 F] PI-2620 uptake to an SUVR of 1.32, with cortical tracer binding remaining within normal limits (Fig. 1b).

Post-mortem examination (three years after first symptom onset) included semiautomated immunohistochemistry on a Ventana BenchMark XT platform (Ventana/Roche, Basel, Switzerland) using primary antibodies at the following dilutions: α -synuclein (mouse monoclonal clone 42, Abcam, Cambridge, UK; 1:2,000), TDP-43 (rat monoclonal clone 1D3, in-house; 1:50), phospho-tau (AT8; mouse monoclonal pSer202/pThr205, Invitrogen/Thermo Fisher, Carlsbad, CA, USA; 1:200), RD3 (3R phospho-tau, mouse monoclonal clone 8E6/C11,

Millipore; 1:800) and RD4 (four-repeat (4R) phospho-tau, mouse monoclonal clone 1E1/A6, Millipore; 1:4,000). The examination revealed:

- FTLD-TDP43 (Subtype A): Widespread TDP-43 protein aggregates, including neuronal cytoplasmic inclusions and short dystrophic neurites, primarily in the frontal and temporal cortices, with involvement of subcortical regions such as the caudate nucleus, putamen, and nucleus accumbens, ventromedial thalamus, amygdala, entorhinal cortex.
- LBD (McKeith: limbic-stage, Braak stage 5): mild α Syn pathology according to Braak-stage 5.
- Tau-pathology: neuronal and glial pathology regarding shape and distribution pattern characteristic of AGD (Saito 4), ARTAG, PART (Braak&Braak II of VI).
- No detectable β -amyloid plaques (Thal-Phase 0).

Secondary findings included mild atherosclerosis and scattered microinfarcts. A summary of the ante-mortem biomarker and imaging results alongside representative post-mortem immunohistochemical findings is shown in Fig. 1.

Discussion and conclusions

The exploration of α Syn co-pathology in FTD is minimal. In one study [4], all FTLD-TDP-43 cases with concurrent LBD pathology had genetic mutations—specifically, two with progranulin mutations and one with a C9orf72 repeat expansion. The clinical phenotype of TBK1-associated FTD is still being elucidated, where some patients show significant early memory impairment, while others may present with extrapyramidal features or cerebellar signs—ranging from PSP-like rigidity and supranuclear gaze palsy to progressive cerebellar ataxia and imaging evidence of mesencephalic or cerebellar atrophy [5, 6]. However, the absence of motor neuron disease (MND) in the current case is noteworthy, given that TBK1 mutations are often associated with FTD-MND.

While TBK1-FTD is primarily associated with TDP-43 (FTLD (subtype B) or MND) pathologies [7], the presence of both AGD, ARTAG and PART in this case adds complexity to the clinical picture. The interpretation of increased tracer uptake, particularly in non-Alzheimer

tauopathies such as AGD, ARTAG and PART, requires further investigation, as the exact clinical relevance of these pathologies is not yet fully understood. In our TBK1-FTD case, basal ganglia SUVRs of 1.28 at baseline and 1.32 at follow-up indicate a mild but measurable tau accumulation, intermediate between cognitively healthy controls and classical PSP-RS, demonstrating that [^{18}F]PI-2620 can also detect subtle non-cortical tau pathologies [8]. Post-mortem AT8 immunohistochemistry confirmed tau pathology in the globus pallidus of the TBK1 carrier, but quantitative AT8 occupancy (%N/Area) was only 0.57, markedly lower than the 4.06 ± 2.45 observed in a reference cohort of seven PSP patients, consistent with a copathological rather than a primary 4R tauopathy [9]. Previous work indicates that neuronal and oligodendroglial tau deposits drive the [^{18}F]PI-2620 PET signal more strongly than astroglial inclusions; a relatively higher proportion of astroglial tau in our case may thus underlie the lower AT8 burden despite positive PET findings. Importantly, [^{18}F]PI-2620 exhibits high affinity for both 3/4R and 4R tau isoforms, with particular selectivity for aggregated 4R species—making it well suited to capture mixed or non-Alzheimer tau pathologies as seen here [10].

Recent studies suggest that TBK1 may influence tau phosphorylation and aggregation, in addition to its role in TDP-43 proteinopathy [11]. The co-occurrence of AGD, ARTAG and PART in this case—with the first described already by Koriath et al., 2017—raises the question of whether TBK1 mutations could predispose to or exacerbate tau-driven neurodegeneration. Further research is needed to clarify these molecular links and their clinical implications.

This case underscores the critical need for comprehensive diagnostic approaches that integrate molecular, imaging, and neuropathological assessments. The findings suggest that TBK1 mutations may predispose patients to a multifaceted neurodegenerative process, highlighting the potential and need for personalized targeted therapeutic strategies.

Abbreviations

4R	four-repeat
AGD	Argyrophilic grain disease
ARTAG	Aging-related tau astroglipathy
αSyn	Alpha-synuclein
BMI	Body mass index
bvFTD	Behavioral variant frontotemporal dementia
CSF	Cerebrospinal fluid
FTD	Frontotemporal dementia
FTLD	Frontotemporal lobar degeneration
LBD	Lewy body disease
PART	Primary age-related tauopathy
PET	Positron emission tomography
SAA	Seed amplification assay
SUVR	standard uptake value ratio
TDP	43-TAR DNA-binding protein 43
TBK1	TANK-binding kinase 1

Author contributions

A.M.B.: Conceptualization, Clinical assessment and diagnosis, Recruitment and clinical characterization, Investigation, Writing—Original Draft, Writing—Review & Editing, Project administration (ethics approval), Data curation, Visualization. S.R.: Neuropathological examination, Immunohistochemistry, Data curation, Visualization, Writing—Review & Editing. V.R.: Neuropathological examination, Immunohistochemistry, Data curation, Visualization, Writing—Review & Editing. E.W.: Clinical data collection, Writing—Review & Editing. S.L.: Writing—Review & Editing. S.V.T.: Writing—Review & Editing. J.G.: Tau PET analysis, Data interpretation, Visualization, Writing—Review & Editing. M.B.: Tau PET analysis, Data interpretation, Visualization, Writing—Review & Editing. J.H.: Neuropathological examination, Immunohistochemistry, Data curation, Visualization, Writing—Review & Editing. A.G.: Conceptualization, Supervision, Writing—Review & Editing. G.U.H.: Conceptualization, Clinical assessment and diagnosis, Supervision, Supervision, Writing—Review & Editing, Visualization. J.L.: Conceptualization, Clinical assessment and diagnosis, Supervision, Writing—Review & Editing, Visualization.

Funding

Open Access funding enabled and organized by Projekt DEAL. Open Access funding enabled and organized by Projekt DEAL. This project was also supported by the German Center for Neurodegenerative Diseases (DZNE, DescribeFTD Study). C.P., G.U.H., J.L. and M.B. were supported by the Deutsche Forschungsgemeinschaft (DFG, German Research Foundation) under Germany's Excellence Strategy within the framework of the Munich Cluster for Systems Neurology (EXC 2145 SyNergy; ID 390857198). J.L. was supported by the German Ministry of Research and Education (Förderkennzeichen: FKZ161L0214B, FKZ161L0214C CLINSPECT-M).

Data availability

Due to the nature of this case report and the inclusion of detailed clinical, genetic, and imaging data, the dataset is not publicly available to protect patient confidentiality. Anonymized data may be shared by the corresponding author upon reasonable request, provided appropriate institutional and ethical approvals are in place.

Declarations

Ethics approval and consent to participate

This study was approved by our Institutional Review Board and patient gave consent.

Competing interests

Alexander Bernhardt is inventor of a patent application related to a quantitative Lewy-fold specific alpha-synuclein seed amplification assay. Sebastian Longen reports full-time employment by AESKU.Diagnostics GmbH. In addition, he is inventor of a patent application related to a quantitative Lewy-fold specific alpha-synuclein seed amplification assay. Svenja V. Trossbach reports full-time employment by MODAG GmbH. In addition, she is inventor of a patent application related to a quantitative Lewy-fold specific alpha-synuclein seed amplification assay. Günter Höglinger is inventor of patents related to the treatment of synucleinopathies (United States Patent No.: US 10,918,628 B2, European Patent Patent No.: EP 17 787 904.6–1109 / 3 525 788). Armin Giese reports employment by and being a shareholder of MODAG GmbH. He is inventor of a patent application related to a quantitative Lewy-fold specific alpha-synuclein seed amplification assay. Johannes Levin reports speaker fees from Bayer Vital, Biogen, Eisai, TEVA and Roche, consulting fees from Axon Neuroscience and Biogen, author fees from Thieme medical publishers and W. Kohlhammer GmbH medical publishers. In addition, he reports compensation for serving as chief medical officer for MODAG GmbH, is beneficiary of the phantom share program of MODAG GmbH. He is inventor of a patent application related to a quantitative Lewy-fold specific alpha-synuclein seed amplification assay. All other authors have no other competing interests to report.

Received: 28 March 2025 / Accepted: 21 July 2025

Published online: 25 July 2025

References

1. Rascofsky K, Hodges JR, Knopman D, Mendez MF, Kramer JH, Neuhaus J et al (2011) Sensitivity of revised diagnostic criteria for the behavioural variant of frontotemporal dementia. *Brain* 134:2456. <https://doi.org/10.1093/brain/awr179>
2. Bernhardt AM, Longen S, Trossbach SV, Rossi M, Weckbecker D, Schmidt F et al (2025) A quantitative Lewy-fold-specific alpha-synuclein seed amplification assay as a progression marker for parkinson's disease. *Acta Neuropathol* 149:20. <https://doi.org/10.1007/s00401-025-02853-y>
3. Freischmidt A, Wieland T, Richter B, Ruf W, Schaeffer V, Müller K et al (2015) Haploinsufficiency of TBK1 causes Familial ALS and fronto-temporal dementia. *Nat Neurosci* 18:631–636. <https://doi.org/10.1038/nn.4000>
4. Forrest SL, Crockford DR, Sizemova A, McCann H, Shepherd CE, McGeachie AB et al (2019) Coexisting lewy body disease and clinical parkinsonism in frontotemporal Lobar degeneration. *Neurology* 92:e2472–e2482. <https://doi.org/10.1212/WNL.00000000000007530>
5. Koriath CAM, Bocchetta M, Brotherhood E, Woollacott IOC, Norsworthy P, Simón-Sánchez J et al (2017) The clinical, neuroanatomical, and neuropathologic phenotype of TBK1-associated frontotemporal dementia: A longitudinal case report. *Alzheimer's Dementia: Diagnosis Assess Disease Monit* 6:75–81. <https://doi.org/10.1016/j.dadm.2016.10.003>
6. Wilke C, Baets J, De Bleecker JL, Deconinck T, Biskup S, Hayer SN et al (2018) Beyond ALS and FTD: the phenotypic spectrum of TBK1 mutations includes PSP-like and cerebellar phenotypes. *Neurobiol Aging* 62. <https://doi.org/10.1016/j.neurobiolaging.2017.10.010>:244.e9-244.e13
7. van der Zee J, Gijssels I, Van Mossevelde S, Perrone F, Dillen L, Heerman B et al (2017) TBK1 mutation spectrum in an extended European patient cohort with frontotemporal dementia and amyotrophic lateral sclerosis. *Hum Mutat* 38:297–309. <https://doi.org/10.1002/humu.23161>
8. Blazhenets G, Soleimani-Meigooni DN, Thomas W, Mundada N, Brendel M, Vento S et al (2023) [18F]PI-2620 binding patterns in patients with suspected alzheimer disease and frontotemporal Lobar degeneration. *J Nucl Med* 64:1980–1989. <https://doi.org/10.2967/jnumed.123.265856>
9. Slemann L, Gnörich J, Hummel S, Bartos LM, Klaus C, Kling A et al (2024) Neuronal and oligodendroglial, but not astroglial, Tau translates to in vivo Tau PET signals in individuals with primary Tauopathies. *Acta Neuropathol* 148:70. <https://doi.org/10.1007/s00401-024-02834-7>
10. Brendel M, Barthel H, van Eimeren T, Marek K, Beyer L, Song M et al (2020) Assessment of 18F-PI-2620 as a biomarker in progressive supranuclear palsy. *JAMA Neurol*. <https://doi.org/10.1001/jamaneurol.2020.2526>
11. Abreha MH, Ojelade S, Dammer EB, McEachin ZT, Duong DM, Gearing M et al (2021) TBK1 interacts with Tau and enhances neurodegeneration in Tauopathy. *J Biol Chem* 296:100760. <https://doi.org/10.1016/j.jbc.2021.100760>

Publisher's note

Springer Nature remains neutral with regard to jurisdictional claims in published maps and institutional affiliations.