



OPEN Structured reporting of neuroendocrine tumors in PET/CT using [¹⁸F]SiTATE - impact on interdisciplinary communication

Anna Hinterberger^{1,2,15}, Lukas Trupka^{3,15}, Sophia Kortbein⁴, Ricarda Ebner⁴, Nicola Fink⁴, Matthias F. Froelich², Dominik Nörenberg², Carmen Wängler^{5,6}, Björn Wängler^{6,7}, Ralf Schirmacher⁸, Adrien Holzgreve⁹, Matthias Brendel^{9,10,11,12}, Stefanie Corradini¹³, Christoph Auernhammer¹⁴, Johannes Rübenthaler⁴ & Freba Grawe^{1,2,4}✉

Our retrospective single-center study aims to evaluate the impact of structured reporting (SR) using a self-developed template on report quality compared to free-text reporting (FTR) in [¹⁸F]SiTATE Positron Emission Tomography/Computer Tomography (PET/CT) for the primary staging and therapy monitoring of patients diagnosed with neuroendocrine tumors (NET). In total 50 patients were included. FTRs and SRs were generated post-examination. All reports were evaluated by a radiologist and a surgeon through a questionnaire to determine their contribution to facilitating clinical decision-making and to assess their completeness, linguistic quality, and overall quality. SR significantly increased the capacity of facilitating therapy decision-making from 32% in FTR to 55% in SR ($p < 0.001$). Trust in the report was significantly higher in SR with a mean of 5.0 (SD = 0.5) vs. 4.7 (SD = 0.5) for FTR ($p < 0.001$). SR received significantly higher mean ratings regarding linguistic quality with 4.7 for SR vs. 4.4 for FTR ($p = 0.004$) and overall report quality with a mean of 4.9 for SR vs. 4.6 for FTR ($p < 0.001$). Concluding that SR enhances the overall quality of reports in [¹⁸F]SiTATE-PET/CTs for NET staging, serving as a tool to streamline clinical decision-making and enhance interdisciplinary communication in the future.

Keywords Neuroendocrine tumor, PET/CT, Structured reporting, Interdisciplinary communication, Somatostatin receptor

Abbreviations

CI	Confidence interval
ENETS	European Neuroendocrine Tumor Society
FTR	Free-text reporting
IASLC	International Association for the Study of Lung Cancer

¹DKFZ Hector Cancer Institute at the University Medical Center Mannheim, Im Neuenheimer Feld 280, 69120 Heidelberg, Germany. ²Department of Clinical Radiology and Nuclear Medicine, Medical Faculty Mannheim, University Medical Center Mannheim, Heidelberg University, Mannheim, Germany. ³Department of General, Visceral and Transplant Surgery, University Hospital, LMU Munich, Munich, Germany. ⁴Department of Radiology, University Hospital of Munich, LMU Munich, Munich, Germany. ⁵Biomedical Chemistry, Clinic of Radiology and Nuclear Medicine, Medical Faculty Mannheim, Heidelberg University, Heidelberg, Germany. ⁶Research Campus M2OLIE, Medical Faculty Mannheim, Heidelberg University, Heidelberg, Germany. ⁷Molecular Imaging and Radiochemistry, Clinic of Radiology and Nuclear Medicine, Medical Faculty Mannheim, Heidelberg University, Heidelberg, Germany. ⁸Division of Oncological Imaging, Department of Oncology, University of Alberta, Edmonton, Canada. ⁹Department of Nuclear Medicine, LMU University Hospital, LMU Munich, Munich, Germany. ¹⁰DZNE-German Center for Neurodegenerative Diseases, Munich, Germany. ¹¹Munich Cluster for Systems Neurology (SyNergy), University of Munich, Munich, Germany. ¹²German Cancer Consortium (DKTK), Partner Site Munich, a Partnership Between DKFZ and Ludwig-Maximilians-Universität München (LMU), Munich, Germany. ¹³Department of Radiation Oncology, University Hospital Munich, LMU Munich, Munich, Germany. ¹⁴Department of Medicine IV, University Hospital of Munich, LMU Munich, Munich, Germany. ¹⁵Anna Hinterberger and Lukas Trupka contributed equally to this work. ✉email: freba.grawe@dkfz.de

NET	Neuroendocrine tumor
PET/CT	Positron Emission Tomography/Computer Tomography
PRRT	Peptide receptor radionuclide therapy
RADS	Reporting and Data Systems
SD	Standard deviation
SiFA	Silicon-Fluoride-Acceptor
SR	Structured reporting
SSTR	Somatostatin receptors
TNM	Tumor, node, metastasis

Neuroendocrine tumors (NETs) are rare malignancies predominantly originating from the endocrine tissue of the gastroenteropancreatic and bronchopulmonary tract^{1,2}. Given the heterogeneous nature of NETs, an accurate assessment of tumor localization, extent, and metastases is crucial for treatment planning (e.g., surgery, peptide receptor radionuclide therapy (PRRT)) to optimize patient's outcome^{3–5}. NETs express a high density of somatostatin receptors (SSTR), which enables their imaging with radiolabeled somatostatin analogs^{6–8}. Currently, the most sensitive method for the diagnostic imaging of NETs is somatostatin receptor positron emission tomography/computed tomography (SSTR-PET/CT) and has been endorsed by various guidelines^{9–13}. Consequently, ⁶⁸Ga labeled somatostatin analogs such as DOTATOC and DOTATATE have been established as the gold standard for primary staging, restaging, and therapy planning of SSTR-expressing tumors^{10,11,14}. The introduction of the novel SSTR-ligand [¹⁸F]-Silicon-Fluoride-Acceptor (SiFA)-TATE ([¹⁸F]SiTATE), a ¹⁸F-labeled somatostatin analog, is gaining increasing relevance in clinical use. This is due to its longer half-life, cost-effective production, and improved tumor-to-background ratios compared to ⁶⁸Ga-radiolabeled tracers^{14,15}.

A key element in the diagnosis of NETs is the written report that harmonizes the imaging results of PET and CT, enabling accurate communication between referring/treating clinicians and nuclear medicine physicians/radiologists. To achieve optimal report quality, radiological and nuclear medicine societies recommend using standardized reporting procedures^{16–19}, as several comparative studies have demonstrated the superiority of structured reporting (SR) over free-text reports (FTR), not only in terms of completeness and extraction of important clinical information but also in evaluations of linguistic quality and readability^{20–24}. In the field of nuclear medicine, first attempts have been made to standardize the acquisition and analysis of molecular imaging, and structured systems have been established to standardized reporting of individual NET lesions using Reporting and Data Systems (RADS) for SSTR-PET/CT^{25,26}. In 2018, the European Neuroendocrine Tumor Society (ENETS) developed a standardized report template for the staging of NET patients based on the experience of an interdisciplinary team²⁵. However, to date, no study has validated the SR template for the diagnosis of NET by SSTR-PET/CT for clinical use.

Therefore, this study aims to investigate whether the use of SR for SSTR-PET/CT in patients with NET can improve patient management and interdisciplinary communication. We hypothesize that SR will positively influence clinical decision-making and streamline the extraction of information from the examinations. Additionally, we will examine the quality of the reports and assess the physician's confidence using SR.

Methods

Study design

This retrospective study was approved by the local Ethics Committee. Data was collected from an institutional database following the principles of the Declaration of Helsinki and its subsequent amendments. All patients gave written consent to undergo [¹⁸F]SiTATE PET/CT according to the regulations of the German Pharmaceuticals Act § 13(2b). Fifty patients diagnosed with NET who underwent [¹⁸F]SiTATE PET/CT for staging and restaging were randomly selected between February 5, 2020, and March 9, 2023.

Image acquisition

[¹⁸F]SiTATE-PET/CTs were acquired on Siemens Biograph mCT flow or Siemens Biograph 64 (Siemens Healthineers, Erlangen, Germany). Scans were performed approximately 90 min after intravenous injection of 232 ± 97 MBq [¹⁸F]SiTATE. PET was acquired with a 2.5 min per bed position. Based on CT scans for attenuation correction, PET images were reconstructed iteratively, with a transaxial 200×200 matrix using TrueX (including TOF, 2 iterations, and 21 subsets) with Gaussian post-reconstruction smoothing (2 mm full-width at half-maximum).

Contrast enhanced CT scans, including the neck, thorax, abdomen, and pelvis were performed in $n=45$ (Imeron 350 mgI/mL, 2.5 mL/s, Bracco Imaging; 1.5 ml/kg body weight). Five patients did not receive contrast agent due to contraindications. All PET/CT scans were analyzed and evaluated using VISAGE PACS Viewer (Visage Imaging GmbH, Berlin, Germany).

FTR and SR

For FTR (assessed in clinical routine), [¹⁸F]SiTATE-PET/CT examinations were reported by a resident in nuclear medicine and radiology, respectively, with rather lower levels of experience (up to 2–3 years of experience in hybrid imaging). These reports were then validated by a board-certified radiologist and nuclear medicine physician, respectively (> 7 years of experience in hybrid imaging).

For SR (assessed additionally for the study), a template was developed using a dedicated software (Smart Reporting GmbH, <http://www.smart-reporting.com>)^{27–30}, incorporating control elements such as yes/no options and single/multiple selections. The goal was to create a template specifically applicable for NETs in SSTR-PET/CT staging, which, in theory, could also be used for other tumor entities that can be examined using

SSTR-PET/CT. [¹⁸F]SiTATE-PET/CTs were subsequently re-reported by one reader, blinded to the FTRs using this template.

The SR is divided in 5 sections:¹ Procedure², Clinical Information³¹, Comparison³², Findings, and³³ Impression. In the “Procedure” section, the applied tracer and dose, the CT contrast agent, and the date of the examination are recorded. The “Clinical Information” section includes patient information and relevant disease history provided by the referring physician at registration. The “Comparison” section lists previous examinations for reference. For the “Findings” section, text modules are generated based on the clinic’s internal free-text report formulations. Sentence elements are combined to create a coherent text with the structure validated by an experienced radiologist (J.R). These elements are based on recommendations of ENETs and the latest guidelines in oncological imaging, such as the international association for the study of lung cancer (IASLC)^{24,34}. The findings are described in detail, including whether the pathology is known from previous examinations or newly detected, the number and localization of metastases, description of recurrent tumor, and SSTR expression (none, physiological, low, moderate, and typical for malignancy; Fig. 1). If additional information has to be added, there is the option to include “further comments” in form of a free-text.

In the “Impression” section, an overall assessment according to the “tumor, node, metastasis” (TNM) classification is provided³⁵. Additionally, an assessment of whether the tumor manifestation is suitable for PRRT is included (Fig. 2).

Report evaluation

50 patients diagnosed with NET whom underwent [¹⁸F]SiTATE-PET/CT between February 5, 2020, and March 9, 2023 got randomly selected and included. A questionnaire was designed to evaluate both FTR and SR. It aimed to determine whether all key questions were answered and to identify any missing information. Additionally, the questionnaire assessed the report’s impact on clinical decision-making and information extraction, and evaluated the completeness of the report. Using a 6-point Likert scale (1 = insufficient, 6 = excellent), the quality of language, overall report quality, and clinicians’ confidence in the report were rated.

A total of 100 reports (50 FTRs and 50 SRs), along with a questionnaire for each report were sent to two physicians: one with 3 years of experience in radiology and nuclear medicine (A.H) and the other with 3 years of experience in visceral surgery (L.T). The questionnaires were completed independently and in a blinded manner. The questionnaire is presented in Fig. 3.

Statistical analysis

Statistical analyses were conducted using IBM SPSS Statistics Version 25 (Armonk, New York, NY, USA). Binominal data were compared using the McNemar test, while the significance of responses on the Likert scale was assessed with the Wilcoxon-Signed-Rank test. Interrater reliability was measured with the Cohen’s Kappa test. The significance level was set at $p = 0.05$.

Sample size calculation

For our calculations, we examined the results of other studies with similar study design and question. A completeness rating of high or very high (>80%) was assumed in 55% of the FTR and 70% of the SR^{20–22}. To statistically verify this assumption with a power of 80% and a significance level of $p = 0.05$, a sample size of $n = 82$

The screenshot displays the Smart Reporting interface. On the left, a PET/CT scan of the abdomen is shown with a red box highlighting a liver metastasis. The main area contains a form with the following sections:

- Procedure:** Neck, Thorax, Abdomen, Skeletal system.
- Findings:**
 - Increased SSR expression: no, physiologically, slightly, moderately, malignancy typical (selected).
 - Position in relation to the liver capsule: subcapsular, non-subcapsular.
 - + Localisation: Lobes of the liver, Segments of liver.
 - + CT morphologic correlate: No, Yes (selected).
 - Comparison to prior imaging examination: unchanged, changed.
 - Further comments: For a more detailed size assessment, please refer to the MRI of 08.11.2020.
 - Newly appeared malignoma-typical SSR-expressing lesions: No, Yes.
- Comparison:** There are prior CT (15.10.2020) and MRI (08.11.2020) scans available for comparison.
- Findings:**
 - Neck:** No suspicious, malignancy typical SSR expressing lymph nodes along the cervical vascular sheath bilaterally, submental and nuchal bilaterally.
 - Thorax:** One lymph node presents with slightly increased SSR-expression in Station 10L (hilar left). Most consistent with a reactive process. Furthermore, no suspicious, malignancy typical SSR expressing lesions are present bilaterally in the axillary, mediastinal, or hilar regions. No suspicious, malignancy typical SSR expressing pulmonary lesions. No pleural effusions. No pneumothorax. No focal pulmonary infiltrates. Normal contrast enhancement of the cardiac chambers and great thoracic vessels. The central pulmonary arteries are patent. No pericardial effusion.
 - Abdomen:** The multiple known liver metastases bilobular present malignancy typical increased SSR expression, exemplary measured in Segment VIII with 2.3 x 2.3 cm. The CT-morphologic correlate shows a homogeneous contrast enhancement. For a more detailed size assessment, please refer to the MRI of 08.11.2020. No evidence of new-onset malignancy-typical SSR-expressing hepatic lesions. The portal vein is open and freely flowing. Hepatic veins are patent. Cholecystectomy. No intrahepatic or extrahepatic bile duct dilatation.

Fig. 1. Self-constructed Smart Reporting (Smart Reporting GmbH, <http://www.smart-reporting.com>) template. Description of liver metastases (a) by stating all findings in the template (b) resulting in an associated coherent text (c).

The screenshot displays the Smart Reporting template interface. On the left, a sidebar lists categories: Procedure, Clinical Information, Comparison, Findings, and Impression. The main area is divided into two sections. The top section, under 'Findings', contains a form with fields for 'Quantity' (one, multiple), 'Increased SSR-expression' (no, physiologically, slightly, moderately, malignancy typical), 'Localisation' (in the liver bilobular), '+ CT morphologic correlate' (No, Yes), 'Comparison to prior imaging examination' (unchanged, changed), 'Further comments' (For more detailed size assessment, please refer to the MRI of 08.11.2020), and 'Newly appeared malignoma-typical SSR-expressing lesions' (No, Yes). The bottom section, under 'Impression', contains a text area with a list of four points: 1. One lesion presents with malignancy typical increased SSR-expression in the tail of the pancreas. Most consistent with the primary tumor. 2. No malignancy typical SSR expressing lymph node metastases. 3. Known metastases present with malignancy typical increased SSR expression in the liver bilobular. For more detailed size assessment, please refer to the MRI of 08.11.2020. 4. Tumor manifestation shows a clear SSR expression as a prerequisite for PRR therapy. The interface includes a 'More modules' button at the bottom right and an 'Export' button at the top right.

Fig. 2. Self-constructed Smart reporting (Smart Reporting GmbH, <http://www.smart-reporting.com>) template. Description of the overall impression of metastases (a) by stating the impression in the template (b) resulting in an associated coherent text (c).

(41 FTR, 41 SR) was required. To ensure that the effect size is not overestimated, the number of cases in the study was increased to $n = 100$.

Results

In our study, we included 50 patients diagnosed with NET, all of whom underwent [^{18}F]SiTATE-PET/CT between February 5, 2020, and March 9, 2023. The summary of patients characteristics is shown in Table 1.

Both reviewers completed 50 questionnaires on SR and 50 questionnaires on FTR, totaling 100 SR and 100 FTR cases. All 200 questionnaires were filled out completely by the 2 reviewers.

Key questions of the referring physicians were answered in 94% of SR vs. 87% of FTR ($p = 0.143$). The information provided was significantly sufficient for decision-making (based on guideline recommendations^{1,5}) regarding surgery vs. conservative therapy in 55% of SR vs. 32% of FTR ($p = 0.001$) and information was adequate for surgical planning in 50% of SR vs. 48% of FTR ($p = 0.824$). Furthermore, SR was significantly helpful in the decision for PRRT therapy in 95% of reports vs. 80% in FTR ($p = 0.003$). In question 1–4 the option “further consultation needed with radiologist” or “further consultation needed with radiologist or pathologist” was not chosen in FTRs or SRs.

Using SR significantly increased report completeness by lowering the key feature miss-rate, at least one key feature was missing in 51% of FTR vs. 11% of SR ($p = 0.001$). The most frequently missed key feature in the SRs was the suitability for PRRT ($n = 7$). Information extraction was considered easy in 48% of SR vs. 45% of FTR ($p = 0.668$). In 7% of SR cases, information extraction was considered time-consuming compared to FTR ($p = 0.668$). The report structure was helpful in 100% of both SR and FTR.

Overall, SRs received significantly higher ratings on the Likert scale compared to FTR as presented in Figs. 4, 5 and 6. The trust of referring physicians in the report was significantly increased by SR with a mean of 4.96 ± 0.49 (95% confidence interval (CI): 4.86–5.06) vs. 4.67 ± 0.55 (CI: 4.56–5.78) for FTR ($p < 0.001$), shown in Fig. 4. The most frequent chosen number in the scale was 5 with 65% for FTR and 82% for SR.

Linguistic quality of the reports was rated significantly higher in SR with a mean of 4.81 ± 0.63 (CI: 4.96–4.93) vs. 4.54 ± 0.70 (CI: 4.4–4.68) for FTR ($p = 0.004$) (Fig. 5). The most frequently chosen number on the scale for FTR and SR was 5 with 54% for FTR and 66% for SR.

Overall report quality was rated 4.56 ± 0.59 (CI: 4.44–4.68) for FTR vs. 4.88 ± 0.56 (CI: 4.77–4.99) for SR, with a statistically significant difference ($p < 0.001$; Fig. 6). The most common rating for both FTR and SR was 5, with 55% of FTRs and 74% of SRs receiving this score.

Discussion

Our study is the first to investigate whether a structured narrative report (SR) for staging neuroendocrine tumor (NET) patients with somatostatin receptor PET/CT (SSTR-PET/CT) enhances clinical communication in an interdisciplinary setting. Our results demonstrate that employing SR in SSTR-PET/CT examinations of NET significantly enhances report completeness, treatment planning, linguistic quality, trust in reports by referring physicians, and overall report quality compared to conventional free-text reports (FTR).

Among 50 patients, 45 underwent re-staging to determine disease status (progression, regression, or stability). Radiologists and nuclear medicine physicians typically compare current oncological status with previous images

Questionnaire for report evaluation

1. Is the key question of the referring physician answered?

☐ Yes

☐ No

☐ Further consultation with radiologist needed

2. Does the provided information enable decision-making regarding surgery vs. conservative therapy?

☐ Yes

☐ No

☐ Further consultation with radiologist needed

3. Is the provided information adequate for surgical planning?

☐ Yes

☐ No

☐ Further consultation with radiologist needed

4. Is the information provided helpful in deciding on possible PRR therapy?

☐ Yes

☐ No

☐ Further consultation with radiologist and possibly pathologist needed

5. Are there missing key features?

☐ Localisation	☐ Changes in comparison to previous exams
☐ Size	☐ Suitability for PRR therapy
☐ SSR expression	☐ Others:

6. How was the effort of information extraction?

☐ Easy

☐ Some effort

☐ Very time-consuming

7. Are the report categories helpful for information extraction?

☐ Yes

☐ No

8. Would you trust the given information? (1 = no trust; 6 = full trust)

1	2	3	4	5	6
---	---	---	---	---	---

9. How would you rate the linguistic quality of the report? (1 = insufficient; 6 = excellent)

1	2	3	4	5	6
---	---	---	---	---	---

10. How would you rate the overall quality of the report? (1 = insufficient; 6 = excellent)

1	2	3	4	5	6
---	---	---	---	---	---

Fig. 3. Self-developed questionnaire.

in FTRs. In our study, there was no significant difference in answering the key question from referring physicians (94% for SR vs. 87% for FTR). However, SRs provided more sufficient information for decision-making regarding surgery versus conservative therapy (55% for SR vs. 32% for FTR). These results align with Schoeppe et al., who found SRs significantly more beneficial for clinical decision-making in B-cell lymphoma patients²². Interestingly, our results showed no significant difference in surgical planning adequacy (50% for SR vs. 48% for FTR), despite studies showing SRs superiority in surgery planning due to clearer, more complete reports^{24,36–38}. This discrepancy may arise because most NET patients in our cohort had already undergone surgery or were receiving biotherapy ($n=31$), thus surgical intervention was not considered for most. SR was significantly helpful for deciding on PRRT therapy (95% of reports vs. 80% for FTR). Molecular imaging RADS, such as SSTR-RADS, focus on assessing individual lesions and further recommendations, leading to better decision-making for PRRT with SRs compared to FTRs^{26,39,40}. Even though our goal was to provide an overall oncological impression rather than describe individual lesions, a structured approach simplifies PRRT decision-making.

Patients characteristics	Total counts (<i>n</i>)
men	27
women	23
Mean age (years)	63
Initial staging	5
Re-staging ¹	45
surgery	14
biotherapy	10
chemotherapy	3
combinational therapy ²	18
PD ³	9
RD ⁴	8
SD ⁵	27
Mixed response	1
Primary gastroenteropancreatic	20
Ileum	15
Small intestine	2
Coecum	1
Stomach	2
Lung	6
Other	30
No metastases	15
Metastases	35
Lymph node metastases	4
Distant metastases	13
Both	18

Table 1. Patients' characteristics of 50 patients diagnosed with NET. ¹Re-staging is defined as a PET/CT scan performed during ongoing therapy or was performed after therapy/surgery. ²Including a combination of PRRT, surgery and/or biotherapy, and/or chemotherapy and/or radiation therapy. ³Progressive disease. ⁴Regressive disease. ⁵Stable disease.

The goal of providing an overall oncological impression in a narrative report, ensuring no lack of depth of information needed for data extraction or clinical management, aligns with ENETS' pursuits²⁵. While the ENETS report is not yet validated, our self-constructed report, based on ENETS' proposal, showed that SR prevents from latter mentioned, as key feature miss rates were lower (51% for FTR vs. 11% for SR). This agrees with Brook et al., showing SR for pancreatic cancer CT-staging improved key feature reporting frequency (e.g., tumor location, size, enhancement, node status, and vascular involvement)²⁴. Similarly, our study showed higher overall SR quality on a 6-point Likert scale (4.88 for SR vs. 4.56 for FTR), consistent with studies demonstrating structured approaches like SSTR-RADS are highly reproducible and accurate^{26,40}. Despite our detailed report, there was no significant difference in the simplicity of information extraction (48% for SR vs. 45% for FTR). However, information extraction from SR was deemed "very time-consuming" in 7% of cases. The time required to create SRs was not quantitatively measured; subjectively, no difference in time was noted between SR and FTR. Previous studies have shown inconsistent results regarding SR time efficiency, and radiologists may need to familiarize themselves with SR tools to optimize their use^{20,37,41,42}. Moreover, different templates to create a narrative SR should be compared in follow-up studies. These studies should also take an interdisciplinary approach (including input from nuclear medicine specialists and radiologists) to evaluate time efficiency in report creation and information acquisition. This would facilitate the development of a template that can be applied universally and reciprocally.

The most crucial criterion for effective communication between nuclear medicine specialists, radiologists, and treating physicians is trust in the report. Our study demonstrated increased trust with SR compared to FTR (4.96 for SR vs. 4.67 for FTR on a 6-point scale). Previous studies have shown that SRs improve surgeons' satisfaction and reduce the perceived need to contact the interpreting radiologist for explanations, indicating more trust in SRs^{43,44}. Similar results were shown for prostate MRI, where SRs were rated superior regarding summary quality and overall report satisfaction⁴⁵. Furthermore, it has been shown that unexperienced reporters themselves stated decreased anxiety to report on SSTR-PET/CT when applying structured reporting systems as SSTR-RADS⁴⁶. In previous studies, clinicians rated clarity of language as the second most important component of a radiology report, after diagnostic accuracy⁴⁷. Nonstandard terminology results in considerable variability, leading to potential ambiguity and inaccurate understanding by referring providers as well as decreased adherence to the international guidelines^{48,49}. In our study, SRs showed significantly higher ratings in linguistic quality (4.81 for SR vs. 4.54 for FTR).

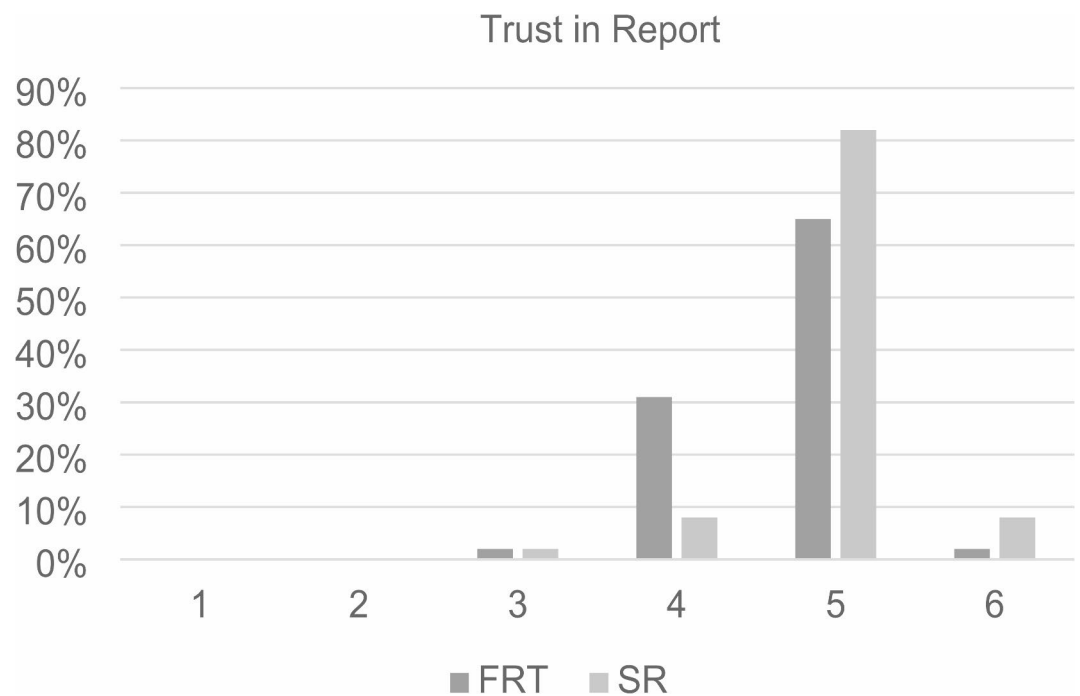

Fig. 4. Trust of referring physicians in the report. Structured reports and free-text reports were rated based on a Likert scale ranging from 1 to 6 (1 = insufficient, 6 = excellent). The diagram illustrates the degree of the trust on the x-axis and the percentage distribution on the y-axis. SR = structured reports, FTR = free-text reports. $p < 0.001$ using Wilcoxon-Signed-Rank test.

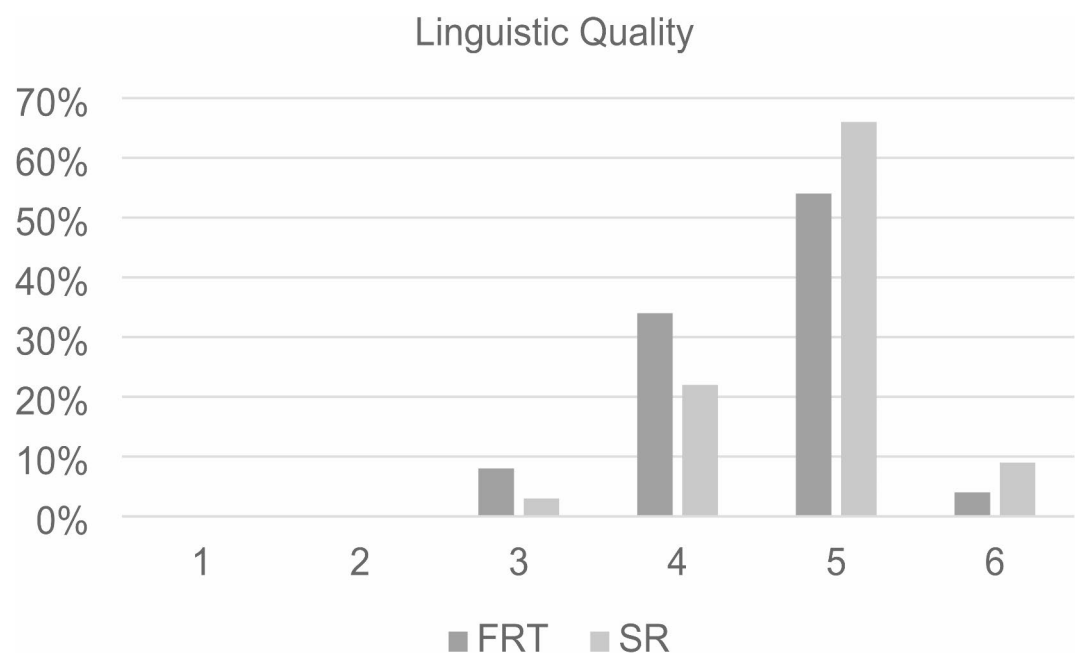

Fig. 5. Linguistic quality of the reports. Structured reports and free-text reports were rated based on a Likert scale ranging from 1 to 6 (1 = insufficient, 6 = excellent). The diagram illustrates the degree of linguistic quality on the x-axis and the percentage distribution on the y-axis. SR = structured reports, FTR = free-text reports. $p = 0.004$ using Wilcoxon-Signed-Rank test.

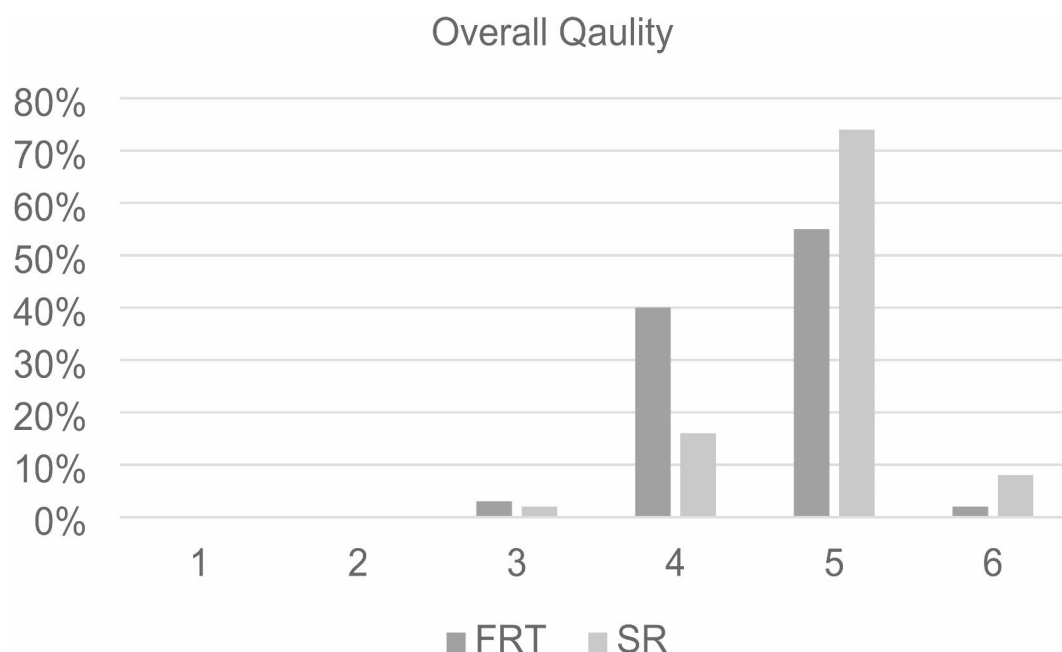

Fig. 6. Overall quality of the reports. Structured reports and free-text reports were rated based on a Likert scale ranging from 1 to 6 (1 = insufficient, 6 = excellent). The diagram illustrates the overall quality of the reports on the x-axis and the percentage distribution on the y-axis. SR = structured reports, FTR = free-text reports. $p < 0.001$ using Wilcoxon-Signed-Rank test.

There is likely to be an increasing trend towards structured reports in nuclear medicine to provide more precise findings and increase clinical acceptance of novel radiotracers in routine practice. However, careful consideration is required in SR development regarding the level of detail and whether prioritizing comprehensive descriptions outweighs making the process more time-efficient. In our template, for example there was even the option to add “further comments” for each finding which makes the report very detailed. The positive outcome for SR in our study cannot be generalized to all SR types used by radiologists, as different formats exist, and the choice of suitable SRs may depend on referring physicians’ preferences.

Although our study was the first to evaluate a complete narrative SR in an interdisciplinary setting for its impact on report quality, further studies are needed to achieve general satisfaction among referring physicians with SRs. Additionally, automated segmentation and calculation of standardized uptake values (SUV) in PET/CTs are advancing and might be integrated into SR tools to further streamline and enhance reporting.

Several limitations must be acknowledged. SRs were not created in clinical practice and not simultaneously with FTR due to the retrospective design. All SRs were created by one reader; future studies should involve various reporting individuals to assess SR stability over FTR. Future evaluations should include multiple readers with different training levels to ensure repeatability and avoid information bias. Most patients included for constructing retrospective SRs underwent re-staging after or during therapy, potentially simplifying reporting compared to initial diagnoses with extensive malignancy spread. Further studies are necessary to evaluate SR in clinical routine with multiple radiologists and nuclear medicine physicians creating SRs, as well as multiple clinicians for report evaluation, to provide additional evidence on the benefits of SR for SSTR-PET/CT examinations.

Conclusion

In our study we found that a structured assessment of SSTR-PET/CTs improved trust in reports, clinical decision-making and overall quality due to complete and comprehensive reporting.

Data availability

The data that support the findings of this study are not openly available due to reasons of sensitivity and are available from the corresponding author upon reasonable request.

Received: 23 September 2024; Accepted: 3 February 2025

Published online: 08 February 2025

References

1. Pavel, M. et al. ENETS Consensus guidelines for the management of patients with liver and other distant metastases from neuroendocrine neoplasms of foregut, midgut, hindgut, and unknown primary. *Neuroendocrinology* **95** (2), 157–176 (2012).
2. Yao, J. C. et al. One hundred years after carcinoid: Epidemiology of and prognostic factors for neuroendocrine tumors in 35,825 cases in the United States. *J. Clin. Oncol.* **26** (18), 3063–3072 (2008).

3. Strosberg, J. et al. Phase 3 trial of (177)Lu-Dotatate for Midgut neuroendocrine tumors. *N Engl. J. Med.* **376** (2), 125–135 (2017).
4. Bodei, L. et al. Long-term tolerability of PRRT in 807 patients with neuroendocrine tumours: the value and limitations of clinical factors. *Eur. J. Nucl. Med. Mol. Imaging.* **42** (1), 5–19 (2015).
5. Pavel, M. et al. Gastroenteropancreatic neuroendocrine neoplasms: ESMO Clinical Practice guidelines for diagnosis, treatment and follow-up. *Ann. Oncol.* **31** (7), 844–860 (2020).
6. Reubi, J. C. et al. Peptide receptors as molecular targets for cancer diagnosis and therapy. *Endocr. Rev.* **24** (4), 389–427 (2003).
7. Haider, M. et al. Somatostatin receptor radionuclide therapy in neuroendocrine tumors. *Endocr. Relat. Cancer.* **28** (3), R81–r93 (2021).
8. Reubi, J. C. et al. Illuminating somatostatin analog action at neuroendocrine tumor receptors. *Trends Pharmacol. Sci.* **34** (12), 676–688 (2013).
9. Grawe, F. et al. Diagnostic performance of PET/CT in the detection of liver metastases in well-differentiated NETs. *Cancer Imaging.* **23** (1), 41 (2023).
10. Yoo, J. et al. Added value of [(68)Ga]Ga-DOTA-TOC PET/CT for characterizing pancreatic neuroendocrine neoplasms: A comparison with contrast-enhanced CT and/or MRI in a large study cohort. *Eur. Radiol.* **31** (10), 7734–7745 (2021).
11. Lee, I. et al. Comparison of diagnostic sensitivity and quantitative indices between (68)Ga-DOTATOC PET/CT and (111)In-Pentetreotide SPECT/CT in neuroendocrine tumors: A preliminary Report. *Nucl. Med. Mol. Imaging.* **49** (4), 284–290 (2015).
12. Boy, C. et al. [Somatostatin receptor PET/CT (SSTR-PET/CT)]. *Nuklearmedizin* **57** (1), 4–17 (2018).
13. Rinke, A. et al. [Practice guideline neuroendocrine tumors - AWMF-Reg. 021–27]. *Z. Gastroenterol.* **56** (6), 583–681 (2018).
14. Niedermoser, S. et al. In vivo evaluation of ¹⁸F-SiFalin-Modified TATE: a potential challenge for ⁶⁸Ga-DOTATATE, the Clinical Gold Standard for Somatostatin Receptor Imaging with PET. *J. Nucl. Med.* **56** (7), 1100–1105 (2015).
15. Wängler, C. et al. Favorable SSTR subtype selectivity of SiTATE: New momentum for clinical [¹⁸F]SiTATE PET. *EJNMMI Radiopharmacy Chem.* **7** (1), 22 (2022).
16. (ESR) ESoR. Good practice for radiological reporting. Guidelines from the European Society of Radiology (ESR). *Insights Imaging.* **2** (2), 93–96 (2011).
17. Morgan, T. A. et al. Reporting initiative of the Radiological Society of North America: Progress and new directions. *Radiology* **273** (3), 642–645 (2014).
18. Dunnick, N. R. et al. The radiology report of the future: A summary of the 2007 Intersociety Conference. *J. Am. Coll. Radiol.* **5**(5), 626–9 (2008).
19. Derlin, T. et al. Konsensusempfehlung Zur Strukturierten Befunderstellung onkologischer PET-Hybridbildgebung. *Rofo* **192** (08), 739–744 (2020).
20. Ernst, B. P. et al. Structured reporting of head and neck ultrasound examinations. *BMC Med. Imaging.* **19** (1), 25 (2019).
21. Geyer, T. et al. Structured reporting using CEUS LI-RADS for the diagnosis of Hepatocellular Carcinoma (HCC)-Impact and advantages on Report Integrity, Quality and Interdisciplinary Communication. *Cancers (Basel)* **13**(3) (2021).
22. Schoeppe, F. et al. Structured reporting adds clinical value in primary CT staging of diffuse large B-cell lymphoma. *Eur. Radiol.* **28** (9), 3702–3709. <https://doi.org/10.1007/s00330-018-5340-3> (2018). Epub 2018 Mar 29. PMID: 29600475.
23. Gassenmaier, S. et al. Structured reporting of MRI of the shoulder - Improvement of report quality? *Eur. Radiol.* **27** (10), 4110–4119 (2017).
24. Brook, O. R. et al. Structured reporting of multiphasic CT for pancreatic cancer: Potential effect on staging and surgical planning. *Radiology* **274** (2), 464–472 (2015).
25. Dromain, C. et al. ENETS standardized (synoptic) reporting for radiological imaging in neuroendocrine tumours. *J. Neuroendocrinol.* **34** (3), e13044 (2022).
26. Grawe, F. et al. Validation of the SSTR-RADS 1.0 for the structured interpretation of SSTR-PET/CT and treatment planning in neuroendocrine tumor (NET) patients. *Eur. Radiol.* **33** (5), 3416–3424 (2023).
27. Pinto Dos Santos, D., Hempel, J. M., Mildenerberger, P., Klöckner, R. & Persigehl, T. Structured reporting in clinical routine. *Rofo* **191** (1), 33–39 (2019).
28. Persigehl, T. et al. Structured reporting of solid and cystic pancreatic lesions in CT and MRI: Consensus-based structured Report templates of the German Society of Radiology (DRG). *Rofo* **192** (7), 641–656 (2020).
29. Radiology ESo. ESR paper on structured reporting in radiology. *Insights into Imaging.* **9** (1), 1–7 (2018).
30. Nobel, J. M. et al. Redefining the structure of structured reporting in radiology. *Insights into Imaging.* **11** (1), 10 (2020).
31. Rinke, A. et al. Placebo-controlled, double-blind, prospective, randomized study on the effect of octreotide LAR in the control of tumor growth in patients with metastatic neuroendocrine midgut tumors: A report from the PROMID Study Group. *J. Clin. Oncol.* **27** (28), 4656–4663 (2009).
32. Swiha, M. M. et al. Survival predictors of (177)Lu-Dotatate peptide receptor radionuclide therapy (PRRT) in patients with progressive well-differentiated neuroendocrine tumors (NETs). *J. Cancer Res. Clin. Oncol.* **148** (1), 225–236 (2022).
33. Panzuto, F. et al. Prognostic impact of tumour burden in stage IV neuroendocrine neoplasia: A comparison between pancreatic and gastrointestinal localizations. *Pancreatology* **19** (8), 1067–1073 (2019).
34. Goldstraw, P. et al. The IASLC Lung Cancer Staging Project: proposals for revision of the TNM stage groupings in the Forthcoming (Eighth) Edition of the TNM classification for Lung Cancer. *J. Thorac. Oncol.* **11** (1), 39–51 (2016).
35. Mary, K. et al. Gospodarowicz (Editor) CWE, James D. Brierley (Editor) *TNM Classification of Malignant Tumours*, 8th Ed. (Wiley, 2016).
36. Nörenberg, D. et al. Structured Reporting of Rectal Magnetic Resonance Imaging in suspected primary rectal Cancer: Potential benefits for Surgical Planning and Interdisciplinary Communication. *Invest. Radiol.* **52** (4), 232–239 (2017).
37. Tuncyurek, O. et al. Structured versus narrative reporting of pelvic MRI in perianal fistulizing disease: Impact on clarity, completeness, and surgical planning. *Abdom. Radiol.* **44** (3), 811–820 (2019).
38. Malik, R. F. et al. Structured CT reporting of pancreatic ductal adenocarcinoma: Impact on completeness of information and interdisciplinary communication for surgical planning. *Abdom. Radiol.* **47** (2), 704–714 (2022).
39. Werner, R. A. et al. MI-RADS: molecular imaging reporting and data systems: Introduction of PSMA- and SSTR-RADS for radiotracers with potential theranostic implications. *Ann. Nucl. Med.* **32**, 512–552 (2018).
40. Ebner, R. et al. Validation of the standardization framework SSTR-RADS 1.0 for neuroendocrine tumors using the novel SSTRtargeting peptide [¹⁸F]SiTATE. *Eur Radiol.* Epub ahead of print (2024).
41. Sabel, B. O. et al. Structured reporting of CT examinations in acute pulmonary embolism. *J. Cardiovasc. Comput. Tomogr.* **11** (3), 188–195 (2017).
42. Johnson, A. J. et al. Cohort study of structured reporting compared with conventional dictation. *Radiology* **253** (1), 74–80 (2009).
43. Poullos, P. D. et al. Structured reporting of Multiphasic CT for Hepatocellular Carcinoma: Effect on Staging and Suitability for Transplant. *AJR Am. J. Roentgenol.* **210** (4), 766–774 (2018).
44. Magnetta, M. J. et al. Evidence-based reporting: A method to optimize prostate MRI communications with referring Physicians. *AJR Am. J. Roentgenol.* **210** (1), 108–112 (2018).
45. Wetterauer, C. et al. Structured reporting of prostate magnetic resonance imaging has the potential to improve interdisciplinary communication. *PLoS One.* **14** (2), e0212444 (2019).
46. Weich, A. et al. Training on reporting and Data System (RADS) for somatostatin-receptor targeted Molecular Imaging can reduce the test anxiety of Inexperienced readers. *Mol. Imaging Biol.* **24** (4), 631–640 (2022).

47. Gunn, A. J. et al. Recent measures to improve radiology reporting: Perspectives from primary care physicians. *J. Am. Coll. Radiol.* **10** (2), 122–127 (2013).
48. Corwin, M. T. et al. Nonstandardized Terminology to describe focal liver lesions in patients at risk for Hepatocellular Carcinoma: Implications regarding clinical communication. *AJR Am. J. Roentgenol.* **210** (1), 85–90 (2018).
49. de Haan, R. R. et al. Adrenal incidentaloma and adherence to International guidelines for Workup based on a Retrospective Review of the type of Language used in the Radiology Report. *J. Am. Coll. Radiol.* **16** (1), 50–55 (2019).

Author contributions

Conceptualization, A.Hi., L.T., F.G.; methodology, A.Hi., L.T., S.K., J.R., F.G., S.C.; software, S.K., J.R., R.E., N.F.; validation, F.G., J.R., R.S., M.F., D.N., C.A.; formal analysis, A.Hi., S.K., L.T.; investigation, A.Hi., L.T., S.K., J.R., F.G., C.W., B.W.; resources, J.R., F.G., A.Ho., M.B.; data curation, A.Hi., L.T., S.K.; writing—original draft preparation, A.Hi., L.T., writing—review and editing, A.Hi., L.T., S.K., F.G., C.W., B.W.; supervision, J.R., F.G.; project administration, A.Hi., L.T., J.R.; All authors have read and agreed to the published version of the manuscript.

Funding

Open Access funding enabled and organized by Projekt DEAL. Adrien Holzgreve was funded by the Deutsche Forschungsgemeinschaft (DFG, German Research Foundation) – 545058105. Matthias Brendel was funded by the Deutsche Forschungsgemeinschaft (DFG) under Germany's Excellence Strategy within the framework of the Munich Cluster for Systems Neurology (EXC 2145 SyNergy – ID 390857198).

Declarations

Competing interests

AHo reports compensation for scientific consulting by ABX advanced biochemical compounds. MB received consulting/speaker honoraria from Life Molecular Imaging, GE healthcare, and Roche, and reader honoraria from Life Molecular Imaging. All the remaining authors declare no conflict of interest.

Ethics approval

The study was conducted according to the guidelines of the Declaration of Helsinki, and approved by the Institutional Review Board (Ethics Committee, Medical Faculty, Ludwig-Maximilians-University Munich; 20-1077; date of approval: 09 December 2020).

Consent to participate

Due to the retrospective nature of the study, the Ethics Committee of the Medical Faculty at Ludwig-Maximilians-University Munich waived the need of obtaining informed consent.

Additional information

Correspondence and requests for materials should be addressed to F.G.

Reprints and permissions information is available at www.nature.com/reprints.

Publisher's note Springer Nature remains neutral with regard to jurisdictional claims in published maps and institutional affiliations.

Open Access This article is licensed under a Creative Commons Attribution 4.0 International License, which permits use, sharing, adaptation, distribution and reproduction in any medium or format, as long as you give appropriate credit to the original author(s) and the source, provide a link to the Creative Commons licence, and indicate if changes were made. The images or other third party material in this article are included in the article's Creative Commons licence, unless indicated otherwise in a credit line to the material. If material is not included in the article's Creative Commons licence and your intended use is not permitted by statutory regulation or exceeds the permitted use, you will need to obtain permission directly from the copyright holder. To view a copy of this licence, visit <http://creativecommons.org/licenses/by/4.0/>.

© The Author(s) 2025