CASE REPORT



Clear cell endometrial carcinoma with high microsatellite instability in a complicated pregnancy: a case report



Fabian Weiss^{1*}, Till Kaltofen^{1,2}, Veronika Kanitz³, Lennard Schröder¹, Bernd Kost¹, Alexander König¹, Maria Delius¹, Sven Mahner¹ and Irene Alba Alejandre¹

Abstract

Background Endometrial carcinomas are the most common female genital malignancies. They are very rare in pregnancy and worldwide less than 60 cases associated with pregnancy are published. No clear cell carcinoma has been described in a pregnancy with a live birth.

Case presentation We present the course of a 43-year-old Uyghur female patient with the diagnosis of endometrial carcinoma with a deficiency in the DNA mismatch repair system in the pregnancy. The malignancy with clear cell histology was confirmed by biopsy following the delivery via caesarean section due to preterm birth of a fetus with sonographically suspected tetralogy of Fallot. Earlier whole exome sequencing after amniocentesis had shown a heterozygous mutation in the MSH2 gene, which was unlikely to be related to the fetal cardiac defect. The uterine mass was initially deemed an isthmocervical fibroid by ultrasound and was confirmed as stage II endometrial carcinoma. The patient was consequently treated with surgery, radiotherapy and chemotherapy. Six months after the adjuvant therapy, re-laparotomy was performed due to ileus symptoms and an ileum metastasis was found. The patient is currently undergoing immune checkpoint inhibitor therapy with pembrolizumab.

Conclusion Rare endometrial carcinoma should be included in the differential diagnosis of uterine masses in pregnant women with risk factors.

Keywords Endometrial neoplasms, Pregnancy, DNA mismatch repair, Clear cell adenocarcinoma, Amniocentesis, Case report

*Correspondence:

Background

Endometrial carcinoma (EC) is the most common genital carcinoma in women in high-income countries with a cumulative risk of 1% by age 75 [1]. While it usually is a cancer in postmenopausal females, up to 25% occur in premenopausal women [1, 2]. Whereas cervix, ovarian or breast cancer is more common in pregnancy [3], endometrial carcinoma in this situation is rare: Worldwide no more than 55 pregnancy-related cases have been published since 1927 [4–8]. Most of these pregnancy-related ECs are diagnosed through dilatation and curettage and are low grade endometrioid carcinomas.



© The Author(s) 2023. **Open Access** This article is licensed under a Creative Commons Attribution 4.0 International License, which permits use, sharing, adaptation, distribution and reproduction in any medium or format, as long as you give appropriate credit to the original author(s) and the source, provide a link to the Creative Commons licence, and indicate if changes were made. The images or other third party material in this article are included in the article's Creative Commons licence, unless indicated otherwise in a credit line to the material. If material is not included in the article's Creative Commons licence and your intended use is not permitted by statutory regulation or exceeds the permitted use, you will need to obtain permission directly from the copyright holder. To view a copy of this licence, visit http://creativecommons.org/licenses/by/4.0/. The Creative Commons Public Domain Dedication waiver (http://creativecommons.org/publicdomain/zero/1.0/) applies to the data made available in this article, unless otherwise stated in a credit line to the data.

Fabian Weiss

fabian.weiss@med.uni-muenchen.de

¹ Department of Obstetrics and Gynecology, University Hospital, Ludwig-Maximilians-University, Marchioninistrasse 15, 81377 Munich, Germany ² Department of Surgery, University Hospital Regensburg, Regensburg,

Germany

³ Institute of Pathology, Faculty of Medicine, Ludwig-Maximilians-University, Munich, Germany

The prevalent subtype of endometrial cancer is estrogen-dependent endometrioid cancer, which has a better prognosis than non-endometrioid cancer such as serous or clear cell carcinoma. Recently a molecular profiling has been established besides traditional histologic subtypes: This new classification reflects genetic aberrations and clinical behavior; namely POLE, microsatellite instable, copy-number-high and copy-number-low tumors [9, 10]. ECs with microsatellite instability (MSI) due to a deficiency in functional mismatch repair proteins (dMMR) such as MLH1, MSH2, MSH6, PMS2 [11] account for 30% of endometrial carcinomas [12, 13]. These mismatch repair proteins correct errors during DNA replication [14]. Resulting deficiencies in this repair system increase the possibility of accumulating gene mutations, especially in conserved repetitive DNA regions called microsatellites. Here, aggregations of mutations lead to microsatellite instability (MSI) [14, 15]. Therefore a deficiency in mismatch repair proteins (dMMR) leads to hypermutation and accelerates carcinogenesis [14], especially for colon and endometrial cancer [16]. If MMR-mutations are germline-located, they provoke an elevated hereditary risk for these cancers-namely, the autosomal dominant inherited Lynch-Syndrome [1, 16, 17].

The molecular classification usually is applied after diagnosis of cancer and guides treatment approaches [18] but we present a case where prenatal testing could have pointed towards subsequent diagnosis of endometrial carcinoma with microsatellite instability in pregnancy.

Case presentation

A 43-year-old Uyghur woman presented herself to our emergency obstetric department with menstruation-like vaginal bleeding in her 5th pregnancy with 24 6/7 weeks of gestation. The patient had conceived spontaneously. In the obstetrical history, the patient had had one vaginal birth and three cesarean deliveries in the last 13 years. Two of the deliveries were late preterm and one was a twin pregnancy. All children were healthy. During the last two pregnancies she suffered from gestational diabetes. Obesity with a BMI of 42 kg/m² and status after laparoscopic cholecystectomy were the only relevant comorbidities. The last cervix PAP smear from the first trimester showed a result without any abnormalities.

A detailed second trimester ultrasound had been performed in an external prenatal care diagnostic clinic 3 weeks prior to the first in house presentation. A tetralogy of Fallot was suspected in the fetal echocardiography. To rule out a genetic syndrome, an amniocentesis was performed externally and showed an unremarkable male karyotyping. In the further molecular workup through whole exome sequencing, a heterozygous pathogen mutation in the MSH2 gene (c.560T > C p.(Leu187Pro)) was detected, which was not considered to be related to the cardiac anomaly.

When the patient presented herself to our clinic with 24 6/7 weeks of gestation, the cervix was 27 mm long, the fetus showed growth according to gestational age and normal Doppler values. On transvaginal ultrasound, a 4.8 cm mass close to the cervix was interpreted as a fibroid, shown in Fig. 1. Due to the preterm bleeding, we started respiratory distress prophylaxis with 12 mg betamethasone i.m., tocolysis with the oxytocin-receptor antagonist atosiban and antibiotics with ampicillin and sulbactam i.v. Bacterial testing revealed ureaplasma parvum and antibiotic treatment was expanded to azithromycin orally. The bleeding regressed.

One week after admission (25 6/7 weeks of gestation), the patient stated increased contractions. An examination showed a three centimeter dilated cervix with a prolapse of the membranes. Laboratory and clinical testing did not show any sign for acute infection. A McDonald rescue cerclage was performed without any complications after thorough informed consent due to imminent preterm birth with the suspected cardiac defect. Perioperative tocolysis with indomethacin was applied. With 26 4/7 weeks of gestation, we observed a recurrence of the bleeding and a new prolapse of the membranes. We indicated an emergency caesarean section.

Intraoperative evaluation of the suspected fibroid, showed necrotizing—extremely vulnerable—tissue in the lower uterine segment. This was removed as completely as possible and sent to histology.

The preterm male, 980 g (APGAR 5/7/9) was admitted to the neonatal intensive care unit after intubation due to

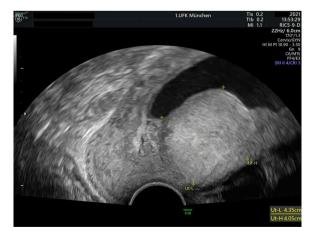

Fig. 1 Transvaginal ultrasound with uterine mass. Transvaginal ultrasound of the cervix and uterine isthmus on admission of the patient with 24 6/7 weeks of gestation. The mass was initially assessed as a fibroid but was later confirmed as a clear cell endometrial carcinoma in the pregnancy via obtaining a specimen at caesarean section

respiratory distress. The tetralogy of Fallot was confirmed by echocardiography. Unfortunately, on day 27 the newborn died from a fulminant sepsis due to necrotizing enterocolitis.

Histology from the uterine biopsy resulted in the diagnosis of a clear cell adenocarcinoma of the endometrium (shown in Fig. 2). P53 was overexpressed with a deficiency in MSH2-repair-protein in immunohistochemistry (shown in Fig. 2) with a preserved expression of MSH6.

A CT scan of thorax and abdomen and a pelvic MRI showed no distant metastasis or locoregional disease. Colonoscopy and gastroscopy showed no pathologic findings.

Four weeks postpartum we performed a laparotomy with hysterectomy, bilateral salpingo-oophorectomy, infragastric omentectomy, pelvic and paraaortal lymphadenectomy. The final pathology revealed a pT2, pN0 (0/45 lymph nodes), L1, V0, Pn0 poorly differentiated clear cell adenocarcinoma of the endometrium progressing to the cervix (UICC-stadium II).

After a prolonged postoperative course, restitution and final wound closure, chemotherapy with carboplatin (AUC5) and paclitaxel (175 mg/m² body surface area) was started two months after the oncological surgery and five cycles were applied every three weeks. A planned sixth dose was not given due to neutropenia, diarrhea and a urinary tract infection. External beam radiotherapy (45 Gy) of the pelvis followed with a simultaneous integrated boost on the former tumor region (50 Gy).

Six months after completion of adjuvant systemic and radiation therapy, the patient presented with signs of an ileus. Multiple adhesions were found in re-laparotomy where an ileum segment was excised and a metastasis measuring 3.6 cm infiltrating the subserous tissue was confirmed. Imaging did not show any further metastatic lesions. After a new prolonged postoperative course with vacuum surgery therapy, the patient is currently undergoing immune checkpoint inhibitor therapy with pembrolizumab.

Discussion and conclusion

This is a case with diagnosis of clear cell type II endometrial cancer in pregnancy, namely after delivery via caesarean section. This presented EC in pregnancy is unique due to its clear cell histology and its diagnosis with a live birth. This combination is exceptional in the scarce entity of pregnancy-related ECs and specifically since diagnosis was made at delivery and not following a dilation and curettage. Due to the aggressive tumor properties and dMMR status, the patient was treated with surgery, radiotherapy and adjuvant chemotherapy. She nevertheless developed recurrence and is now under treatment with pembrolizumab according to current guidelines [18–21].

An interesting aspect is, that the diagnosis of a MSH2 mutation, leading to a MSI-high/dMMR status, was initially made through fetal whole exome sequencing. Amniocentesis with subsequent determination of fetal karyotype is a standard procedure if ultrasoundguided suspected fetal anomalies occur. Whole exome sequencing can be furthermore done if conventional testing remains unremarkable [22]. This showed a result, unlikely to be related to the sonographically described fetal cardiac abnormality, but potentially indicating a parental hereditary condition. This MSH2 gene mutation in the fetal genetic testing could have guided towards the rare diagnosis of endometrial carcinoma in the pregnancy, especially in the case of a suspected fibroid in the lower uterine segment. As mentioned, alterations in MSH2 gene lead to a deficiency in the mismatch repair

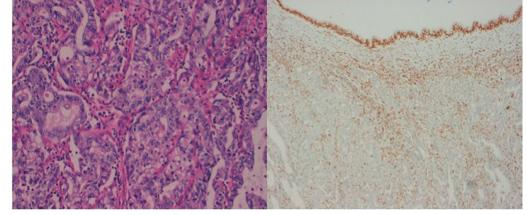

Fig. 2 Histological sample of endometrial carcinoma. Histological specimen showing a clear cell endometrial carcinoma on hematoxylin and eosin staining (x 20 magnification) and loss of MSH2 on immunohistochemistry staining (x 10 magnification)

system and aggregation of mutations can cause carcinogenesis. Suspicion for EC in pregnancy could lead to the diagnostic dilemma of potential adverse peritoneal tumor spillage [18] through uterotomy necessary for delivery via caesarean section. Tissue was only obtained at delivery and was originally assessed as a necrotizing fibroid, but emphasizes the need for confirmation by biopsy of suspicious masses also in pregnancy. In this situation, presumption of possible uterine malignancies is difficult to verify through biopsy without risking the ongoing pregnancy and potential tumor spread through the access route. This is specific to uterine masses since other gynecologic and non-gynecologic tumors can be safely detected through intervention, biopsy or surgery.

While EC in pregnancy is a rare entity [23], it is mostly found at dilation and curettage for miscarriage in the first trimester or in the postpartum period due to prolonged bleeding. The literature shows only four cases that were diagnosed during pregnancy or at delivery [5, 24–26]: Wall describes a case where a biopsy was taken from a bleeding cervical lesion at 5 months of gestation, leading to the later diagnosis of adenocarcinoma of the uterine corpus [26]. Schammel et al. performed a caesarean section for premature rupture of fetal membranes and intraoperative endometrial curettage resulted in diagnosis of a G1 endometrioid adenocarcinoma [25]. Shiomi et al. performed abdominal hysterectomy for diagnosis of placenta accreta with 35 weeks of gestation and histopathology revealed a G1 endometrioid adenocarcinoma [5]. Most recently, a G2 endometrioid adenocarcinoma was diagnosed after examination of the placenta following premature rupture of membranes by Maeda and colleagues [24]. No other EC types besides endometrioid adenocarcinoma were described in these cases.

Type I endometrial carcinoma is more common in premenopausal women than type II non-endometrioid carcinomas including clear cell carcinoma [16]. We could only identify one pregnancy-related case with clear cell endometrial carcinoma: Ohwada and colleagues described a clear cell adenocarcinoma simultaneous in uterus and ovary. In contrast to our case, this was diagnosed 17 months postpartum [27].

Most pregnancy-related endometrial carcinomas are low grade carcinomas, since only three high grade cases can be found in the literature: Laing-Aiken et al. diagnosed a G3 adenocarcinoma 6 weeks postpartum via dilatation and curettage for suspected retained products of conception [4]. Kodoma et al. reported a G3 adenosquamous carcinoma seven months postpartum [28] and Ota et al. described an extensive progressing G3 tumor in the pregnancy which was diagnosed as atypical polypoid adenomyoma but managed conservatively before conception [29]. More commonly, EC in pregnancy or puerperium are well-differentiated (G1) endometrioid adenocarcinomas with minimal invasive disease [4-7, 30]. These tumors seem to have a good prognosis, similar to tumors without association to pregnancy. Endometrial carcinomas with serous, clear cell or undifferentiated histology are defined as high grade without histologic grading [19, 31]. Thus, the presented clear cell endometrial cancer is a high grade tumor.With dMMR EC in pregnancy being a rare entity, a universal screening for MSI through fetal genetic testing is not reasonable. With growing diagnostic tools in prenatal care and possible increasing number of genetic results, an interdisciplinary approach and thorough genetic counseling is necessary to improve women's health in pregnancy. If dMMR is detected prenatally, clinical and imaging exams could be considered due to association with Lynch syndrome and breast cancer in pregnancy [32] but most importantly EC since this is the most common tumor with dMMR [33]. Radiomic profiling from MRI [34] or potentially ultrasound exams [35] showed to refine tumor characteristics and this might replace molecular profiling for treatment guidance in the future after confirmation of cancer. However none of the non-invasive techniques have been validated in pregnancy.

If masses are suspected, especially with a mutation in a known high-risk gene, biopsy at or immediately after delivery must be performed. More than 90% of cases of dMMR EC are endometrioid [33, 36]. In clear cell EC only 20% are suspected of being deficient in MMR [33]. So even with the known MSH2 mutation and ultrasound evidence of a uterine mass, we could not have expected a clear cell carcinoma in pregnancy.

Besides genetic alterations, high estrogen levels facilitate endometrial carcinomas. This can result from obesity, infertility, polycystic ovarian syndrome, anovulatory cycles among others [28]. A history of gestational diabetes also doubles the risk for endometrial cancers [37]. The presented patient was diagnosed with gestational diabetes in two earlier pregnancies and had an elevated BMI. Both existent risk factors do favor type I, and especially dMMR subtypes, but not type II EC [38, 39]. The patient exhibited only few risk factors for EC, but they are not even associated with the diagnosed type II endometrial carcinoma.

Endometrial carcinoma is a rare tumor entity in pregnancy. This case shows, EC should be included as a differential diagnosis for fibroid-like tumors in patients with risk factors like bleeding, obesity, gestational diabetes and especially with proven mutations. Suspicion of abnormal masses in the pregnancy should be followed up with obtaining a histology sample latest at delivery to not further delay diagnosis of possible aggressive carcinomas. However, no diagnostic algorithm can be deducted as this case report is limited due to the rare presentation of a gynecological malignancy in pregnancy.

We describe a case of clear cell endometrial adenocarcinoma diagnosed during cesarean delivery in the 27th week of pregnancy through obtaining tissue of a suspicious uterine mass. This should increase awareness to include rare endometrial cancer as a differential diagnosis of uterine masses in pregnant women, especially with risk factors such as bleeding or underlying genetic aberrations.

Abbreviations

APGAR	Apgar Score
AUC5	Target area under the concentration versus time curve
BMI	Body mass index
cm	Centimeters
CT	Computer tomography
dMMR	Mismatch repair deficient
EC	Endometrial carcinoma
ECs	Endometrial carcinomas
g	Grams
G1	Well differentiated, low grade
G2	Moderately differentiated, intermediate grade
G3	Poorly differentiated, high grade
Gy	Gray
i.m.	Intramuscular
i.v.	Intravenous
m ²	Square meters
mg	Milligrams
mm	Millimeters
MMR	DNA mismatch repair system
MRI	Magnetic resonance imaging
MSI	Microsatellite instability
p53	Tumor protein 53
PAP	Papanicolaou
POLE	Polymerase-epsilon-mutated
UICC	Union for International Cancer Control

Acknowledgements

Part of this research was presented as a poster abstract with the title "Erstdiagnose eines klarzelligen MMR-defizienten Endometriumkarzinoms in der Schwangerschaft" on the 64th congress of the German Society for Gynecology and Obstetrics (DGGG) on October 12–15, 2022, Munich, Germany.

Author contributions

IA and TK identified the research need for publication of this case report. FW drafted the original manuscript, which was initially edited by TK and IA. All authors made research contributions, literature search and helped to sort the course in the oncology, obstetric and genetic context. All authors contributed personally in the patient care throughout the course. All authors read and approved the final manuscript.

Funding

Open Access funding enabled and organized by Projekt DEAL. There was no funding for this research project.

Availability of data and materials

Since this is a case report, all data is confidential due to protect the patient's identity. The medical records are accessible by all authors. Information regarding the literature search can be requested from F.W.

Declarations

Ethics approval and consent to participate

A consultation with the ethics committee is not necessary for this case report. The report was registered as project-no. 23-0005. The ethics committee of the Ludwig-Maximilians-University Munich, Germany has confirmed that it has no objections to publication.

Consent for publication

Written informed consent was obtained from the patient for publication of this case report and any accompanying images. A copy of the written consent is available for review by the Editor-in-Chief of this journal.

Competing interests

SM discloses research funding, advisory board membership and honorary or travel expenses from AbbVie, AstraZeneca, Clovis, Eisai, GlaxoSmithKline, Hubro, Medac, MSD, Novartis, Nykode, Olympus, PharmaMar, Pfizer, Roche, Sensor Kinesis, Teva, Tesaro. The other authors declare that they have no competing interests.

Received: 4 January 2023 Accepted: 21 May 2023 Published online: 09 July 2023

References

- Morice P, Leary A, Creutzberg C, Abu-Rustum N, Darai E. Endometrial cancer. Lancet (London, England). 2016;387(10023):1094–108.
- Rizzuto I, Nicholson R, Dickinson K, Juang HJ, MacNab W, Rufford B. A case of incidental endometrial adenocarcinoma diagnosed in early pregnancy and managed conservatively. Gynecol Oncol Rep. 2019;28:101–3.
- Amant F, Berveiller P, Boere IA, Cardonick E, Fruscio R, Fumagalli M, *et al.* Gynecologic cancers in pregnancy: guidelines based on a third international consensus meeting. Ann Oncol. 2019;30(10):1601–12.
- Laing-Aiken Z, Ooi S, Mylvaganam G, Xie H, Ludlow J, Pather S. Grade 3 endometrioid adenocarinoma of the lower uterine segment diagnosed 6 weeks after a term delivery: a case report and literature review. Gynecol Oncol Rep. 2021;38: 100884.
- Shiomi M, Matsuzaki S, Kobayashi E, Hara T, Nakagawa S, Takiuchi T, *et al.* Endometrial carcinoma in a gravid uterus: a case report and literature review. BMC Pregnan Childbirth. 2019;19(1):425.
- Saciragic L, Ball CG, Islam S, Fung-Kee-Fung M. Incidental endometrial carcinoma diagnosed at first trimester pregnancy loss: a case report. J Obst Gynaecol Canada. 2014;36(11):1010–3.
- Hannuna KY, Putignani L, Silvestri E, Pisa R, Angioli R, Signore F. Incidental endometrial adenocarcinoma in early pregnancy: a case report and review of the literature. Int J Gynecol Cancer. 2009;19(9):1580–4.
- Schumann EA. Observation upon the coexistance of carcinoma fundus uteri and pregnancy. Trans Am Gynecol Soc. 1927;52:245–56.
- 9. Gebauer G, Fehm TN. Neue Aspekte in Diagnostik und Therapie des Endometriumkarzinom. Gynakologe. 2022;55:211–4.
- Marnitz S, Walter T, Schömig-Markiefka B, Engler T, Kommoss S, Brucker SY. A modern approach to endometrial carcinoma: will molecular classification improve precision medicine in the future? Cancers. 2020;12(9):2577.
- Schulmeyer CE, Bader S, Hübner H, Rübner M, Fasching PA. NGS zur Selektion innovativer Therapien–Was bringt das? Gynakologe. 2021;54(3):164–74.
- Uppendahl L, Mullany SA, Winterhoff B. Molecular characterization of endometrial cancer and therapeutic implications. Curr Opin Obstet Gynecol. 2017;29(1):35–9.
- Zighelboim I, Goodfellow PJ, Gao F, Gibb RK, Powell MA, Rader JS, et al. Microsatellite instability and epigenetic inactivation of MLH1 and outcome of patients with endometrial carcinomas of the endometrioid type. J Clin Oncol. 2007;25(15):2042–8.
- 14. Li K, Luo H, Huang L, Luo H, Zhu X. Microsatellite instability: a review of what the oncologist should know. Cancer Cell Int. 2020;20:16.
- Malapelle U, Parente P, Pepe F, De Luca C, Pisapia P, Sgariglia R, et al. Evaluation of micro satellite instability and mismatch repair status in

different solid tumors: a multicenter analysis in a real world setting. Cells. 2021;10(8):1878.

- Banno K, Yanokura M, Iida M, Masuda K, Aoki D. Carcinogenic mechanisms of endometrial cancer: involvement of genetics and epigenetics. J Obstet Gynaecol Res. 2014;40(8):1957–67.
- 17. Lu KH, Broaddus RR. Endometrial cancer. N Engl J Med. 2020;383(21):2053–64.
- Concin N, Matias-Guiu X, Vergote I, Cibula D, Mirza MR, Marnitz S, et al. ESGO/ESTRO/ESP guidelines for the management of patients with endometrial carcinoma. Int J Gynecol Cancer. 2021;31(1):12.
- Leitlinienprogramm Onkologie (Deutsche Krebsgesellschaft DK, AWMF). S3-Leitlinie Endometriumkarzinom, Langversion 2.0: AWMF- Registernummer: 032/034-OL; 2022 [cited 2022 27/12/2022]. https://www.leitl inienprogramm-onkologie.de/leitlinien/endometriumkarzinom/
- Dayan D, Janni W, Pfister K. Aktuelle Diagnostik und Therapie des Endometriumkarzinoms. Gynakologe. 2022;55(3):197–210.
- Uleer C, Wight E, van Oorschot B, Panke JE, Dauelsberg T, Letsch A, et al. Nachsorge, Rezidivbehandlung, psychoonkologische Aspekte, Rehabilitation, Physiotherapie und Palliativversorgung des Endometriumkarzinoms. Die Gynäkologie. 2022;55(7):509–15.
- Yadava SM, Ashkinadze E. Whole exome sequencing for prenatal diagnosis in cases with fetal anomalies: criteria to improve diagnostic yield. J Genet Couns. 2019;28(2):251–5.
- Amant F, Brepoels L, Halaska MJ, Gziri MM, Calsteren KV. Gynaecologic cancer complicating pregnancy: an overview. Best Pract Res Clin Obstet Gynaecol. 2010;24(1):61–79.
- 24. Maeda T, Nishimura M, Sogawa E, Kaji T, Irahara M, Iwasa T. Pathological examination of a placenta leading to the diagnosis of endometrial carcinoma: a case report. Mol Clin Oncol. 2022;16(1):24.
- Schammel DP, Mittal KR, Kaplan K, Deligdisch L, Tavassoli FA. Endometrial adenocarcinoma associated with intrauterine pregnancy. A report of five cases and a review of the literature. Int J Gynecol Pathol. 1998;17(4):327–35.
- Wall JA, Lucci JA Jr. Adenocarcinoma of the corpus uteri and pelvic tuberculosis complicating pregnancy; report of case with delivery of live infant and successful recovery. Obstet Gynecol. 1953;2(6):629–35.
- Ohwada M, Suzuki M, Ohno T, Saito K, Sato I. Appearance of primary endometrial and ovarian clear cell adenocarcinoma 17 months postpartum. Acta Cytol. 1998;42(3):765–8.
- Kodama J, Yoshinouchi M, Miyagi Y, Kobashi Y, Kamimura S, Okuda H, et al. Advanced endometrial cancer detected at 7 months after childbirth. Gynecol Oncol. 1997;64(3):501–6.
- Ota E, Nomura H, Omatsu K, Takazawa Y, Takeshima N. A case of endometrial carcinoma progressed during pregnancy resulting in fetal death. Int Cancer Conf J. 2020;9(3):159–61.
- Zhou F, Qian Z, Li Y, Qin J, Huang L. Endometrial adenocarcinoma in spontaneous abortion: two cases and review of the literature. Int J Clin Exp Med. 2015;8(5):8230–3.
- Murali R, Davidson B, Fadare O, Carlson JA, Crum CP, Gilks CB, et al. Highgrade endometrial carcinomas: morphologic and immunohistochemical features, diagnostic challenges and recommendations. Int J Gynecol Pathol. 2019;38:S40–63.
- 32. Nguyen B, Venet D, Azim HA Jr, Brown D, Desmedt C, Lambertini M, et al. Breast cancer diagnosed during pregnancy is associated with enrichment of non-silent mutations, mismatch repair deficiency signature and mucin mutations. NPJ Breast Cancer. 2018;4:23.
- Evrard C, Alexandre J. Predictive and prognostic value of microsatellite instability in gynecologic cancer (endometrial and ovarian). Cancers. 2021;13(10):2434.
- 34. Hoivik EA, Hodneland E, Dybvik JA, Wagner-Larsen KS, Fasmer KE, Berg HF, *et al.* A radiogenomics application for prognostic profiling of endometrial cancer. Commun Biol. 2021;4(1):1363.
- Bogani G, Chiappa V, Lopez S, Salvatore C, Interlenghi M, D'Oria O, et al. Radiomics and molecular classification in endometrial cancer (The ROME Study): a step forward to a simplified precision medicine. Healthcare (Basel, Switzerland). 2022;10(12):2464.
- Kanopiene D, Vidugiriene J, Valuckas KP, Smailyte G, Uleckiene S, Bacher J. Endometrial cancer and microsatellite instability status. Open Med (Warsaw, Poland). 2015;10(1):70–6.

- Liu Y, Chen X, Sheng J, Sun X, Chen GQ, Zhao M, *et al*. Complications of pregnancy and the risk of developing endometrial or ovarian cancer: a case–control study. Front Endocrinol. 2021;12: 642928.
- Amankwah EK, Friedenreich CM, Magliocco AM, Brant R, Courneya KS, Speidel T, *et al*. Anthropometric measures and the risk of endometrial cancer, overall and by tumor microsatellite status and histological subtype. Am J Epidemiol. 2013;177(12):1378–87.
- China S, Sinha Y, Sinha D, Hillaby K. Management of gynaecological cancer in pregnancy. Obstet Gynaecol. 2017;19(2):139–46.

Publisher's Note

Springer Nature remains neutral with regard to jurisdictional claims in published maps and institutional affiliations.

Ready to submit your research? Choose BMC and benefit from:

- fast, convenient online submission
- thorough peer review by experienced researchers in your field
- rapid publication on acceptance
- support for research data, including large and complex data types
- gold Open Access which fosters wider collaboration and increased citations
- maximum visibility for your research: over 100M website views per year

At BMC, research is always in progress.

Learn more biomedcentral.com/submissions

